

Mandibular Involvement in Recurrent Multifocal Osteomyelitis Associated with SAPHO Syndrome

^{*}Igor-Moreira Hazboun¹, Thiago-Pires Brito¹, Vanessa-Gonçalves Silva¹, Carlos-Eduardo-Monteiro Zappelini¹, Leopoldo-Nizam Pfeilsticker²

Abstract

Introduction:

SAPHO syndrome is defined as the association of a group of rare sterile osteoarticular disorders and inflammatory skin diseases whose etiology, although not yet determined, probably involves genetic, immunological and infectious mechanisms. The recurrent multifocal osteomyelitis, an inflammatory disease, can be associated with this syndrome even as a single event.

Case Report:

A case of a young female patient, with a definite diagnosis of SAPHO and an inflammatory mandibular atypical disease for which therapeutic options with immunosuppressants were being used, is reported. The adverse evolution of the clinical conditions led to the hypothesis that the patient suffered from associated mandibular odontogenic bacterial osteomyelitis. The extraction of all teeth was recommended. After our evaluation, we recommended a conservative treatment, and after 2 months of treatment with an endovenous antibiotic, the patient showed improvement of clinical and laboratory results.

Conclusion:

Early diagnosis is necessary to avoid successive and unnecessary tooth loss in the treatment of chronic osteomyelitis mandibular.

Keywords:

Mandibular involvement, Osteomyelitis, SAPHO syndrome.

Received date: 15 Aug 2016 Accepted date: 22 Nov 2016

¹Department of Otolaryngology Head and Neck, State University of Campinas, Faculty of Medical Sciences, Campinas, Sao Paulo, Brazil.

²Otorhinolaryngologist, Coordinator of Ambulatory Surgery and Maxillofacial Traumatology, State University of Campinas, Faculty of Medical Sciences, Sao Paulo, Brazil.

^{*}Corresponding Authors:

Vital Brasil Street, 251. Campinas City/SP, Brazil, Postal Code 13083-888, City of Campinas – SP, Brazil Tel: +55 19 35217423, E-mail: igorhazboun@hotmail.com

Introduction

The SAPHO syndrome (synovitis acronym, acne, pustulosis, hyperostosis and osteitis) was described in the 80s by Chamot and defines the association of a rare group of sterile inflammatory bone-joint disorders with skin diseases (1). With an estimated prevalence of 1: 10,000, the bone-joint manifestations represent a diagnostic and therapeutic challenge since they may precede skin changes in years (2,3).

The recurrent multifocal osteomyelitis, which involves the mandible, is an inflammatory disease characterized by recurrent episodes of intense regional pain often accompanied by trismus, paresthesia and progressive deformity of the mandible and can be an isolated manifestation of SAPHO syndrome (4,5).

The mandibular osteomyelitis in SAPHO syndrome is an aseptic phenomenon and can usually be treated conservatively with the use of immunosuppressive agents. The occurrence of bone kidnappings and abscesses is not part of the syndrome and it raises suspicion for bacterial mandibular osteomyelitis, which may be treated with antibiotic therapy (6).

The aim of this report is to warn physicians about the relationship between chronic mandibular osteomyelitis and SAPHO syndrome. In those cases, the use of antibiotics as a sole therapy may fail, leading to extreme attitudes and a compromised prognosis. The extensive knowledge of this syndrome and its various manifestations is necessary for proper therapeutic management.

Case Report

A female patient, of 27 years, was diagnosed with SAPHO syndrome and nonspecific combined immune deficiency when she was six. She presented with chronic recurrent multifocal osteomyelitis as the main manifestation of the syndrome, including involvement of the mandible. Since the age of six, multiple biopsies on the patient, especially in the ankle joint, confirmed the presence of aseptic osteomyelitis. Prescribed with a recurrent use of pamidronate, the patient had sequels like osteoporosis and growth failure caused by steroids being continuously maintained at varying doses.

Four years ago, she began to complain of mandibular pain, which was intermittent and did not cease with painkillers and antiinflammatory steroids. At this time, she also underwent bone scans showing intense mandibular osteoclastic activity.

Since then, the patient presented with several clinical and laboratory signs of inflammatory activity of the underlying disease. Several unsuccessful therapeutic approaches have been attempted, such as thalidomide and azathioprine, which is associated with corticosteroids. Due to the persistence of the active disease, the use of pamidronate was suspended two years ago when monoclonal antibody infliximab was introduced.

Nine months ago, the mandibular pain got significantly worse and restriction of the mouth opening and chewing was noted. At the time, the patient was using steroids in addition to infliximab. The adverse evolution of the clinical condition, paired with the worsening of inflammatory evidences and the finding of febrile peaks led to the hypothesis that the patient was suffering from bacterial mandibular osteomyelitis associated with dental foci.

The patient's CT scan of the face showed relatively homogeneous bone sclerosis, diffuse body and branches of the mandible, fat obliteration of the bone marrow without cortical thickness, bilateral condylar hypoplasia, and retrognathia (Figs.1,2).

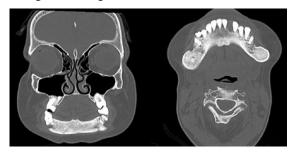

Fig1: Face CT scan with bone windowing in coronal and axial sections showing homogeneous diffuse bone sclerosis of the mandible, with fat obliteration of bone marrow without cortical thickening.

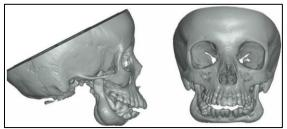

Fig2: Three-dimensional facial reconstruction showing diffuse bone sclerosis of body and branches of the mandible associated with bilateral hypoplasia condyle and retrognathia.

The bone scintigraphy SPECT/CT with technetium99m showed increased blood flow to the mandible. It also showed diffuse heterogeneous uptake of the radiopharmaceutical in marked degree to the fullest extent of the mandible, compatible with osteomyelitis in activity (Fig.3). Observed changes in the shoulders, humeral head, and hip joints were already present in a previous study and remained unchanged.

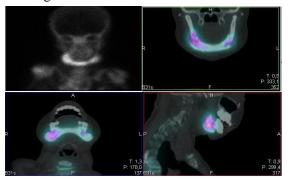

Fig3: Bone scintigraphy with technetium-99m showing increased blood flow to the mandible, with diffuse heterogeneous uptake of the radiopharmaceutical in marked degree to the fullest extent of the mandible, compatible with osteomyelitis in activity

A dental evaluation was requested, revealing generalized periodontitis, pulp vitality and grade 3 mobility of all mandibular teeth. A complete mandibular extraction and debridement of the periodontal region was suggested. Fearing the increased risk of fracture by the presence of mandibular bone thinning, it was requested that we assess the patient and jointly perform the proposed procedure. However, after detailed analysis and multidisciplinary discussion, we proposed a conservation treatment because of the chronic nature of SAPHO syndrome and the frequent association of diffuse osteomyelitis sclerosing mandible. After two months of antibiotic intravenous therapy (amoxicillin+ clavulanate), the clinical condition of the patient and the laboratory tests improved. After antibiotic treatment, the patient continued to use infliximab for 12 months associated with oral corticosteroids. The patient reported no pain. It was also observed that she had grade 1 mobility in some dental elements, no periodontitis and showed satisfactory mouth opening and chewing. Under these conditions, we tried to terminate corticosteroid treatment. However, the recurrence of pain led to the resumption of the drug.

Discussion

SAPHO syndrome was proposed as a term for group of conditions with similar а Musculoskeletal manifestations. In particular. these conditions include the hyperostosis of the anterior chest wall, the synovitis and aseptic multifocal osteomyelitis observed in association with skin conditions such as palmoplantar pustulosis, severe acne, and hidradenitis suppurativa (7). This condition is rare and is characterized by intermittent episodes of painful arthritis which can be disabling. Patients with SAPHO usually have musculoskeletal complaints. However, the diagnosis can be difficult in cases where there is only bone involvement without skin lesions (8).

The etiology of the syndrome is still unclear, but probably involves genetic, immunological and infectious mechanisms. The potential pathogenic role of infectious agents in genetically predisposed individuals was only suggested once. Microorganisms such as Propionibacterium acnes (bacteria associated with acne) were detected in bone biopsies (9).

SAPHO syndrome can present a favorable intermittent course in most cases. However it can also present as a chronic course, which is associated with progressive and with debilitating pain and requires aggressive treatment approaches.

Chronic osteomyelitis diffuse sclerosing of the mandible could be a unique osteoarticular manifestation of SAPHO syndrome. The involvement of the mandible is found in almost 10% of syndrome cases, and all patients should have full body scans in the search for other inflammatory foci. Late diagnosis of SAPHO in cases of mandibular osteomyelitis can lead to ineffective or inadequate treatments and serious sequelae such as temporomandibular ankylosis, which often requires aggressive surgical procedures which could normally be prevented (10,11). The classification of mandibular osteomyelitis as bacterial osteomyelitis or as osteomyelitis associated with **SAPHO** syndrome is recommended (6). The diagnostic bacterial osteomyelitis criteria for are suppuration and osteolytic change. Mandibular SAPHO osteomyelitis in syndrome is characterized by non-suppurative involvement and radiographic changes in periosteal lamellar type reaction, external bone resorption and enlargement of the bones.

Currently, because there is no cure, the treatment of this syndrome is still empirical and focused on symptom control. Various treatment regimens with many drugs (including antiinflammatory drugs, systemic corticosteroids, sulfasalazine. methotrexate, cyclosporin, leflunomide, calcitonin) are often unable to control the disease and expose patients to their side effects. There was a significant improvement in disease control with the use of derivatives of bisphosphonates and tumor necrosis factor α anti-(anti-TNF α) (12). SAPHO syndrome cases successfully handled bv pamidronate and zoledronic acid. bisphosphonates and infliximab (antiTNF- α) have been reported in the literature (13,14). In a severe case of SAPHO, although the treatment with adalimumab (anti-TNF- α) has determined after 48 weeks to complete clinical remission of the cutaneous and osteo-articular manifestations, a follow up with imaging tests progression of osteoarticular revealed involvement with maintained osteitis (15). According to Garcovich et al, TNF-a antagonists have been used as a third-line therapy but there are few studies with long-term follow-up (15). A case of SAPHO with diffuse sclerosing osteomyelitis of the mandible was successfully treated with prednisone and bisphosphonates by Hatano et al (16). Other cases and small series have reported good results after intravenous treatment with bisphosphonates. The bone specific alkaline phosphatase (a marker of bone formation) and cross-linked pyridinoline telopeptide of type I collagen carboxy (marker for bone resorption) showed a marked decrease with the use of pamidronate (17). Oxygen therapy in a hyperbaric chamber is also described as a therapeutic option, but it is still controversial (18). Despite the occurrence of mandibular osteonecrosis as a side effect in the prolonged use of oral bisphosphonates for non-oncologic indications, it is well defined and should be considered (19). It is also known that prolonged use of corticosteroids is the leading cause of non-traumatic osteonecrosis (20). However, our investigation scintigraphy showed no significant change in hip condition, which is the most commonly affected spot in these circumstances. We must consider that after more than 15 months of pamidronate suspension, the clinical condition was still

evolving unfavorably, and after stabilization, any removal of steroids promoted pain return. Thus, the current clinical condition maintained in our patient for more than 12 months indicates that, for now, the synergic action of infliximab and corticosteroids is favorable for the patient.

In rare cases, surgery would be more effective than a conservative treatment. In general, surgical intervention may be suggested when there is limited mandibular function such as lesions affecting the temporomandibular joint, limiting the mouth opening, and causing varying degrees of ankylosis. Other indications would be cosmetic disfigurement, progressive pain and the failure of conservative therapy (8). Wide resection of the mandibular bone and immediate reconstruction with microvascular flaps is one of the surgical procedures used. Surgery is usually a last resort once the results are temporary with recurring symptoms.

We emphasize that chronic osteomyelitis diffuse sclerosing of the mandible must be distinguished from microbial osteomyelitis with suppuration, a phenomenon that can coexist and is often confused with the first one. Bacterial osteomyelitis is easily cured by antibiotic treatment. On the other hand, the isolated use of those drugs is generally ineffective when sclerosing chronic osteomyelitis and SAPHO syndrome are present.

SAPHO syndrome's natural evolution is associated with exacerbations and remissions, leading to debilitating conditions with persistent pain. Few patients will have a self-limited course of the disease. For this reason, although the patient could be stable after a year, it's important to keep tracking the patient for an indefinite period because of the strong possibility of recurrence of the mandibular frame.

Conclusions

The functional outcome in the treatment of mandibular chronic osteomyelitis associated with SAPHO syndrome depends on early individualized diagnosis and therapeutic management. Therapies with multiple immunomodulatory agents and antibiotics, in the presence of associated infections, can minimize sequelae. avoiding unnecessary invasive procedures such as surgery and tooth avulsion.

Mandibular Involvement in Recurrent Multifocal Osteomyelitis Associated with SAPHO Syndrome

References

1. Nguyen MT, Borchers A, Selmi C, Naguwa SM, Cheema G, Gershwin ME. The SAPHO syndrome. Semin Arthritis Rheum. 2012 Dec;42(3):254-65.

2. Mochizuki Y, Omura K, Hirai H, Kugimoto T, Osako T, Taguchi T. Chronic mandibular osteomyelitis with suspected underlying synovitis, acne, pustulosis, hyperostosis, and osteitis (SAPHO) syndrome: a case report. J Inflamm Res. 2012; 5: 29-35.

3. Burgemeister LT, Baeten DL, Tas SW. Biologics for rare inflammatory diseases: TNF blockade in the SA PHO syndrome. Neth J Med. 2012 Dec; 70 (10): 444-9.

4. Kuijpers SC, de Jong E, Hamdy NA, van Merkesteyn JP. Initial results of the treatment of diffuse sclerosing osteomyelitis of the mandible with bisphosphonates. J Craniomaxillofac Surg. 2011 Jan; 39(1):65-8.

5. Aubry-Rozier B, Basch A, Dudler J. Diffuse sclerosing osteomyelitis of the mandible and SAPHO. Rev Med Interne. 2012 Jun;33(6):e34-7.

6. Suei Y, Taguchi A, Tanimoto K. Diagnosis and classification of mandibular osteomyelitis. Oral Surg Oral Med Oral Pathol Oral Radiol Endod. 2005 Aug;100(2):207-14.

7. Magrey M, Khan MA. New insights into synovitis, acne, pustulosis, hyperostosis, and osteitis (SAPHO) syndrome. Curr Rheumatol Rep. 2009 Oct; 11(5):329-33.

8. Karadag-Saygi E, Gunduz OH, Gumrukcu G, Akyuz G. SAPHO syndrome:

misdiagnosed and operated. Acta Reumatol Port. 2008 Oct-Dec;33(4):460-3.

9. Assmann G, Simon P. The SAPHO syndrome - are microbes involved? Best Pract Res Clin Rheumatol. 2011 Jun;25(3):423-34.

10. Fleuridas G, Teysseres N, Ragot JP, Chikhani L, Favre-Dauvergne E. Diffuse sclerosing osteomyelitis of the mandible and SAPHO syndrome. Rev Stomatol Chir Maxillofac. 2002 Apr;103(2):96-104.

11. Zemann W, Pau M, Feichtinger M, Ferra-Matschy B, Kaercher H. SAPHO syndrome with affection of the mandible: diagnosis, treatment, and review of literature. Oral Surg Oral Med Oral Pathol Oral Radiol Endod. 2011 Feb;111(2):190-5. **12.** Olivieri I, Padula A, Palazzi C. Pharmacological management of SAPHO syndrome. Expert Opin Investig Drugs. 2006 Oct; 15(10):1229-33

13. Ben Abdelghani K, Dran DG, Gottenberg JE, Morel J, Sibilia J, Combe B. Tumor necrosis factoralpha blockers in SAPHO syndrome. Rheumatol. 2010 Aug 1;37(8):1699-704.

14. De Souza A, Solomon GE, Strober BE. SAPHO syndrome associated with hidradenitis suppurativa successfully treated with infliximab and methotrexate. Bull NYU Hosp Jt Dis. 2011; 69(2): 185-7.

15. Garcovich S, Amelia R, Magarelli N, Valenza V, Amerio P. Long-term treatment of severe SAPHO syndrome with adalimumab: case report and a review of the literature. Am J Clin Dermatol. 2012 Feb 1;13(1):55-9.

16. Hatano H, Shigeishi H, Higashikawa K, Shimasue H, Nishi H, Oiwa H, et al. A case of SAPHO syndrome with diffuse sclerosing osteomyelitis of the mandible treated successfully with prednisolone and bisphosphonate. J Oral Maxillofac Surg. 2012 Mar; 70(3):626-31.

17. Yamazaki Y, Satoh C, Ishikawa M, Notani K, Nomura K, Kitagawa Y. Remarkable response of juvenile diffuse sclerosing osteomyelitis of mandible to pamidronate. Oral Surg Oral Med Oral Pathol Oral Radiol Endod. 2007 Jul;104(1):67-71.

18. Baltensperger M, Grätz K, Bruder E, Lebeda R, Makek M, Eyrich G. Is primary chronic osteomyelitis a uniform disease? Proposal of a classification based on a retrospective analysis of patients treated in the past 30 years. J Craniomaxillofac Surg. 2004 Feb;32(1):43-50.

19. Lapi F, Cipriani F, Caputi AP, Corrao G, Vaccheri A, Sturkenboom MC, et al. Bisphosphonates Efficacy-Safety Tradeoff (BEST) study group. Assessing the risk of osteonecrosis of the jaw due to bisphosphonate therapy in the secondary prevention of osteoporotic fractures. Osteoporos Int. 2013 Feb;24(2):697-705.

20. Weinstein RS. Glucocorticoid-induced osteoporosis and osteonecrosis. Endocrinol Metab Clin North Am. 2012 Sep;41(3):595-611.