Original Article

The Nasal Smear for Eosinophils, Its Value, and Its Relation to Nasal Mucosal Eosinophilia in Allergic Rhinitis

*Mehdi Bakhshaee¹, Mohammad Fereidouni², Mehdi Farzadnia³, Abdol-Reza Varasteh⁴

Abstract

Introduction:

There is no single test as a gold standard for the diagnosis of allergic rhinitis (AR). The aim of this study was to assess the usefulness and validity of nasal smear as a quick, easy and inexpensive diagnostic method for diagnosis of allergic rhinitis.

Materials and Methods:

This study was conducted in a university hospital setting. Nasal smears were taken from 39 patients with a clinical history of nasal allergy and a positive skin prick test to at least one aeroallergen as well as 26 controls without any history and negative test. Biopsy specimens from the inferior turbinate as well as nasal smears of 19 cases including 9 patients and 10 controls with the same criteria were taken. Nasal smears and biopsy slides were stained with Giemsa and Hematoxilin-Eosin and were examined blindly by two separate pathologists.

Results:

Fifty one percents of the patients and 11.5% of the controls showed eosinophilia in their nasal smear (\geq 10% eosinophils, *P*=0.001). The sensitivity of nasal eosinophil count as a diagnostic test for AR was 51.3% with a specificity of 88.5%, a positive predictive value of 87% and a negative predictive value of 54%. Eosinophilia in nasal biopsies was found in 44% and 30% of allergic patients and controls respectively. There was no significant correlation between symptoms or positive skin tests with either smear eosinophilia or tissue eosinophilia.

Conclusion:

Evaluation of eosinophils in nasal smear is an insensitive but fairly specific test for the diagnosis of allergic rhinitis. It seems that the nasal secretions and nasal tissue represent two distinct cellular compartments.

Keywords:

Eosinophilia, Nasal mucosa, Rhinitis

Received date: 6 Jan 2010 Accepted date: 18 May 2010

*Corresponding author:

¹Ear, Nose, Throat Research Center, Department of otorhinolaryngolgy, Mashhad University of Medical Sciences, Mashhad, Iran

²Birjand University of Medical Sciences, Birjand, Iran

³Department of pathology, Mashhad University of Medical Sciences, Mashhad, Iran

⁴Immunology Research Center, Department of immunobiochemistery, Mashhad University of Medical Sciences, Mashhad, Iran

Ghaem Hospital, Mashhad University of Medical Sciences, Mashhad, Iran. E-mail: bakhshaeem@mums.ac.ir, Tel: +985118413492, Fax: +985118413492

Introduction

rhinitis is IgE-mediated Allergic an hypersensitivity reaction in nasal mucosa which is characterized by sneezing, itching, watery nasal discharge and a sensation of nasal obstruction. Depending on the part of the world, the rate of symptoms attributed to allergic rhinoconjunctivitis ranges from 1.4 to 39.7% of the population (1). A characteristic feature of allergic inflammation is local accumulation of inflammatory cells including lymphocytes, mast cells, eosinophils, Т basophils and neutrophils (2). Release of various mediators from these cells is responsible for the symptoms of allergic rhinitis which can be divided into early or delayed (late) phase response (3).

Accumulation of additional inflammatory cells such as eosinophils and T cells occurs in response to various chemokines. These inflammatory cells can be easily identified in nasal mucosa or secretions by performing nasal biopsies and then, preparing nasal smears to confirm the diagnosis of allergic rhinitis. Moreover, these methods are simple, reproducible, easy to perform and costeffective as compared to other tests e.g. skin test or radioallergosobent prick test (RAST), etc (3).

The present study was planned to evaluate the diagnostic value of nasal smear as a simple, noninvasive and inexpensive method for diagnosing allergic rhinitis and comparing it's validity to nasal tissue biopsy.

Materials and Methods

In a prospective, cross-sectional controlled and single-blinded study, we analyzed the value of nasal secretion and tissue eosinophilia in diagnosis of allergic rhinitis. The study was approved by Research Ethics Committee of Mashhad Medical School, Mashhad, Iran and was conducted in Imam Reza Hospital and Immunology Research Center, Mashhad, Iran. Participants were recruited through regional advertising from September 2006 to August 2007. Nasal smears were taken from 39 patients with a clinical history of perennial allergic rhinitis and a positive skin prick test to at least one aeroallergen as well as 26 controls without history of any allergic diseases and negative skin prick test to the same panel of aeroallergens as patients' group. Biopsy specimens were taken from the inferior turbinate of all patients as well as 10 Complete allergic controls. work up including history of special stress on allergic disorders. total serum IgE, allergic symptoms and physical examination was carried out for all cases. Participants taking local or systemic corticosteroids or those with chronic rhinosinusitis were excluded. Nasal smears and biopsy slides were stained with both Giemsa and Hematoxilin-Eosin method and were examined blindly by two separate pathologists. А smear was considered positive for eosinophilia when there was more than 10% eosinophils of total leukocytes and for mucosal eosinophilia (tissue biopsy) with at least more than three eosinophils in each high power field (X 40) of microscopic slide.

The data were analyzed using SPSS (PC version 11.5) software. Proportion equality test was used for two independent populations and chi–square test was done to compare those populations. P<0.05 were considered significant.

Results

In the control group, 10 were males and 16 were females, while in the study group, 20 and 19 were males and females respectively. The mean age was 22 and 24 years for patients and controls, respectively (range: 6-56 years). Table 1 shows the demographic characteristics of patients and controls.

51% and 11.5% of the patients and the controls demonstrated nasal smear eosinophilia respectively, and the difference was statistically significant (P=0.001) (Fig 1,2).

The sensitivity for nasal smear eosinophilia in the diagnosis of allergic rhinitis was 51.3% with a specificity of 88.5% and a positive and negative predictive value of 87% and 54%, respectively. The specificity of test was increased to 100% when the rate of eosinophilia was considered more than 50% but at the same time the sensitivity of the test declined (Fig 4).

 Table 1: Demographic characteristic of patients and controls.

Group	Age (mean) / Sex Range (year) (F/M)		Family history (Allergy)
Smear			
Patients (39)	21.67 / (6-56)	19/20	60%
Controls (26)	22.54 / (6-38)	9/17	46%
Tissue			
Patients (9)	21.78 / (17-56)	8/1	33-3%
Controls (10)	22.8 / (6-37)	7/3	60 %

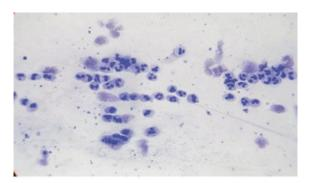

Fig 1: Infiltration of neutrophils in nasal smear. (May Granwald-Giemsa, 10×40)

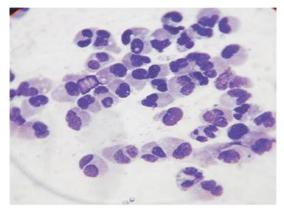

Fig 2: Infiltration of eosinophils in nasal smear. (May Granwald-Giemsa, 10×40)

For nasal biopsies, 44% of the patients and 30% of the controls had eosinophilia in turbinate specimens (Fig 5,6), but differences was not significant (P>0.05).

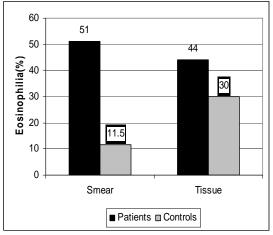

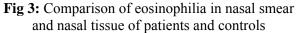

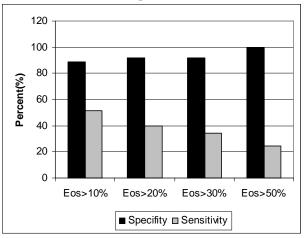

Fig 4: Specificity and sensitivity of eosinophilia in nasal smears with different cut off values

There was a positive significant correlation between smear eosinophilia and mean total serum IgE while for nasal biopsy we couldn't find such correlation between biopsy eosinophilia and total serum IgE (Table 2).

Table 2: The association between mean total IgE and eosinophilia in nasal smear and nasal tissue among allergic rhinitis patients.

Group		Mean IgE U/ml) / Range	Р
Smear eosinophilia	Positive	199 (77-990)	0.018
	Negative	113 (52-620)	
Tissue eosinophilia	Positive	176 (84-880)	0 (75
	Negative	107 (25-545)	0.675

There was no significant correlation among symptoms or positive skin tests with neither smear eosinophilia nor mucosal eosinophilia (P>0.05).

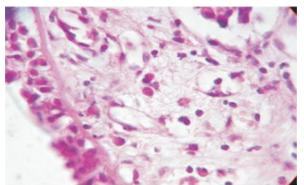

Fig 5: Infiltration of eosinophils in lamina propria. (H&E, 10×100)

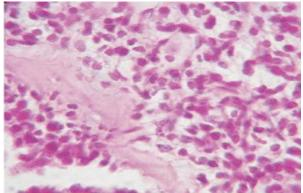

Fig 6: Infiltration of lymphocytes in lamina propria. (H&E, 10×100)

Discussion

Rhinitis is a heterogeneous disorder characterized by one or more of the following nasal symptoms: sneezing, itching, rhinorrhea, and/or nasal congestion. Studies reflect a more accurate prevalence of rhinitis but are likely to continue to underreport this disease (4,5).

There are many different causes of rhinitis in children and adults. Approximately 50% of all cases of rhinitis are caused by an IgE mediated reaction to allergens. In this case symptoms arise as a result of local inflammation induced by aeroallergens such as pollens, molds, animal dander and house dust mites. The immune response involves the release of inflammatory mediators and the activation and recruitment of different inflammatory cells to the nasal mucosa (6). Infiltration of inflammatory cells is evident in both seasonal and perennial form, although the magnitude of these cellular changes is somehow different in seasonal and perennial allergic rhinitis (7).

Although the type of infiltrating cells and pattern of inflammation is varied among different studies but generally accepted, allergic rhinitis (AR) is characterized the recruitment of eosinophils into the nasal mucous.

Increased numbers of eosinophils are within nasal lavage reported (8.9).secretions, smear, brush and biopsy samples in perennial AR compared with healthy nasal mucous (8-14). Inflammatory cellular infiltrates of eosinophils and basophilic metachromatic cells are the hallmark of the atopic nasal responses in allergic rhinitis. Nasal cytologic examination for these cells not only establishes the diagnosis of allergic rhinitis but is also useful in the follow up of patients and evaluation the efficacy of treatment (14). In general, numbers of eosinophils tend to be lower in perennial disease, in contrast to seasonal disease, with the proviso that this depends on the level of seasonal allergen exposure (15,16). Nasal samples reveal biopsy epithelial accumulation similar to that identified in seasonal disease as well as increases within the lamina propria (12). However, this finding is not invariable and may reflect both the degree of atopic sensitization and the level of perennial allergen exposure (17).

Miller et al claimed that the nasal smear for eosinophils appears to be a reliable diagnostic test with moderately high sensitivity and high specificity (18).

Allergic rhinitis is considered to be male predominant diseases, in our study there was a mild predominance for males. Although the onset of allergic rhinitis can occur at any time of life, 70% of these develop it before 30 years of age and in our study 60% patients were <30 years of age (19).

In our study three patients (11.5%) had increased number of eosinophils in control

Group. This is in agreement with Mygrind and Murray et al who reported increased eosinophils in 11% and 17% of their controls respectively (20,21).

In 51% of patients, eosinophilia was evident in their nasal smears, which is higher than the study by Chanda et al (3) and Lans et al (22). However some studies have shown higher positive rates of 81% and 69.2% (23, 24).

In spite of new techniques for allergic rhinitis diagnosis, still nasal smear specifically for eosinophilia has some role either in diagnosis or treatment evaluation (25-28).

The present study showed that smear eosiniphilia is more sensitive and specific than biopsies for the detection of allergic rhinitis and this is in agreement with finding of Mygrind et al (20). However results of another study has shown that biopsies are better than smears (3).

Conclusion

The result of this study showed that evaluation of eosinophils in nasal smear is an insensitive but fairly specific test for the diagnosis of allergic rhinitis. In addition, it sees that the nasal secretions and nasal tissue represent two distinct cellular compartments. *Acknowledgment*

This study was supported by Research Vice Presidency of Mashhad University of Medical Sciences. The authors wish to thank Dr M T Shakeri for his kind assistance in statistical analysis and Mr Niazi for his technical help.

References

1. Beasley R. The international study of asthma and allergies in childhood (ISAAC) steering committee. Worldwide variation in prevalence of symptoms of asthma, allergic rhinoconjunctivitis and atopic eczema: ISAAC. The international study of asthma and allergies in childhood (ISAAC) steering committee. Lancet 1998; 351: 1225-32.

2. Varney VA, Jacobson MR, Sudderick RM. Immunohistology of the nasal mucosa following allergen- induced rhinitis: Identification of activated T lymphocytes, eosinophils and neutrophils. Am Rev Respir Dis 1992; 146: 170-6.

3. Chanda R, Aggarwal AK, Kohli GS, Jaswal TS, Gupta KB. Comparative study of nasal smear and biopsy in patients of allergic rhinitis. Indian J Allergy Asthma Immunol 2002; 16(1): 27-31.

4. Wright AL, Holberg CJ, Martinez FD, Halonen M, Morgan W, Taussig LM. Epidemiology of physician-diagnosed allergic rhinitis in childhood. Pediatrics 1994; 94: 895-901.

5. Meltzer EO. The prevalence and medical and economic impact of allergic rhinitis in the United States. J Allergy Clin Immunol 1997; 99: 805-28.

6. Dykewicz MS, Fineman S, Skoner DP. Diagnosis and management of rhinitis: Complete guidelines of the joint task force on practice parameters in allergy, asthma and immunology. American Academy of Allergy, Asthma, and Immunology. Ann Allergy Asthma Immunol 1998; 81: 478-518.

7. Howarth PH. Eosinophils and rhinitis. Clin Exp Allergy 2005; 5: 55-63.

8. Lim MC, Taylor RM, Naclerio RM. The histology of allergic rhinitis and its comparison to cellular changes in nasal lavage. Am J Resp Crit Care Med 1995; 151: 136-44.

9. Tveld CD, Garrelds IM, Koenders S, Vanwijk RG. Relationship between nasal hyperactivity, mediators and eosinophils in patients with perennial allergic rhinitis and controls. Clin Exp Allergy 1996; 26: 903-8.

10. Bhadari CM, Baldwa VS. Relative value of peripheral blood, secretion and tissue eosinophilia in the diagnosis of different patterns of allergic rhinitis. Ann Allergy 1976; 37: 280-4.

11. Elkhalil M, Fiore L, Bellioni P, Cantani A, Corgiolu M, Businco L. Evaluation of nasal and blood eosinophilia in children suffering from perennial allergic rhinitis treated with beclomethasone dipropionate. Allergol Immunopathol 1983; 11: 225-8.

12. Bradding P, Feather IH, Wilson S, Bardin P, Holgate ST, Howarth PH. Immunolocalisation of cytokines in the nasal mucosa of normal and perennial rhinitis subjects: The mast cell as a source of IL-4, IL-5 and IL-6 in human allergic inflammation. J Immunol 1993; 151: 3853-65.

13. Bradding P, Feather IH, Wilson S, Holgate ST, Howarth PH. Cytokine immunoreactivity in seasonal rhinitis: Regulation by a topical corticoid. Am J Respir Crit Care Med 1995; 151: 1900-6.

14. Jirapongsananuruk O, Vichyanond P. Nasal cytology in the diagnosis of allergic rhinitis in children. Ann Allergy Asthma Immunol 1998; 80(2): 165-70.

15. Salib R, Lau L, Howarth PH. Nasal lavage fluid concentrations of eotaxin-1 in naturally occurring allergic rhinitis: Relationship to disease activity, nasal luminal eosinophil influx, and plasma protein exudation. Clin Exp Allergy 2005; 35(8): 995-1002.

16. Wilson SJ, Lau L, Howarth PH. Inflammatory mediators in naturally occurring rhinitis. Clin Exp Allergy 1998; 28: 220-7.

17. Knight A, Underdown BJ, Connell JT, Nedzelski J, Elie R. Immunological parameters in perennial rhinitis. Clin Allergy 1979; 9: 159-66.

18. Miller RE, Paradise JL, Friday GA, Fireman P, Voith D. The nasal smear for eosinophils. Its value in children with seasonal allergic rhinitis. Am J Dis Child 1982; 136(11): 1009-11.

19. Bellonti JA, Wallerstedt DB. Allergic rhinitis update: Epidemiology and nature history. Allergy Asthma Proc 2000; 21: 367-70.

20. Mygrind N, Weeks B, Dirksin A, Johnson NJ. Perenial rhinitis: An analysis of skin testing, serum IgE and blood and smear eosinophilla in 201 patients. Clin Otolaryngol 1978; 3: 189-96.

21. Murray AB, Anderson DO. The epidemiologic relationship of clinical nasal allergy to eosinophils and to goblet cells in the nasal smears. J Allergy 1969; 43: 1.

22. Lans DM, Alfano N, Rocklin R. Nasal eosinophilia in allergic and non allergic rhinitis usefulness of the nasal smear in the diagnosis of allergic rhinitis. Allerg Proceed 1989; 10: 275-80.

23. Gobach M, Hermans J, Kaptein A, Ridderikhoff J, Mulder J. Nasal smear eosinophilia for the diagnosis of allergic rhinitis and eosinophilic non-ellergic rhinitis. Scand J Primary Health Care 1996: 14: 116-47.

24. Romero JM, Scadding G. Eosinophilia in nasal recreations compared to skin prick test and nasal challenge test in the diagnosis of nasal allergy. Rhinology 1992; 30: 169-75.

25. Pignatti P, Pala G, Pisati M, Perfetti L, Banchieri G, Moscato G. Nasal blown secretion evaluation in specific occupational nasal challenges. Int Arch Occup Environ Health 2010; 83(2): 217-23.

26. Canakcioglu S, Tahamiler R, Saritzali G, Alimoglu Y, Isildak H, Guvenc MG, et al. Evaluation of nasal cytology in subjects with chronic rhinitis: A 7-year study. Am J Otolaryngol 2009; 30(5): 312-7.

27. Luo H, Yan NB, Liu J, Tao ZZ, Zeng PF, Jiang Y, et al. [Relationship between nasal discharge eosinophils and responses to treatment of inhaled glucocorticosteroid in patients with allergic rhinitis]. Zhonghua Er Bi Yan Hou Tou Jing Wai Ke Za Zhi 2009; 44(3): 209-13. (Chinese)

28. Uller L, Emanuelsson CA, Andersson M, Erjefält JS, Greiff L, Persson CG. Early phase resolution of mucosal eosinophilic inflammation in allergic rhinitis. Respir Res 2010; 11(1): 54.