

# Overexpression of Lysosome-Associated Membrane Protein 1 in Oral Squamous Cell Carcinoma and its Correlation with Tumor Differentiation and Metastasis

\*Mohammad Ali Ranjbar<sup>1</sup>, Maryam Jamshidi<sup>2</sup>

## Abstract

#### Introduction:

The overexpression of lysosome-associated membrane protein 1 (LAMP1) has been demonstrated in different types of cancers, such as ovarian carcinoma, esophageal squamous cell carcinoma, breast cancer, and colorectal carcinoma. Nonetheless, the expression of LAMP1 in oral squamous cell carcinoma (OSCC) has not been investigated yet.

## Materials and Methods:

This cross-sectional study was conducted on 65 patients with OSCC selected from the Department of Pathology of Shiraz University of Medical Sciences. The control group comprised 55 tissues of normal oral epithelium. The expression of LAMP1 in OSCC tissue samples was assessed using immunohistochemistry (IHC) analysis. The association between LAMP1 and clinicopathological features of patients with OSCC was also evaluated.

### Results:

The expression of LAMP1 was significantly higher in OSCC tissues, as compared to that in normal tissues (P<0.001). The chi-square analysis indicated that the high LAMP1 expression was correlated with the degree of tumor differentiation and metastasis (P=0.014).

### Conclusions:

The obtained results pointed to the overexpression of LAMP1 in OSCC, as well as its correlation with tumor grade and metastasis; therefore, LAMP1 might have a role to play in OSCC pathogenesis and could be regarded as an independent prognostic marker in oral squamous cell carcinoma.

## Keywords:

Immunohistochemistry, LAMP1, Oral squamous cell carcinoma

Received date: 12-Oct-2020 Accepted date: 28-Sep-2021

<sup>\*</sup>Please cite this article; Ranjbar MA, Jamshidi M. Overexpression of Lysosome-Associated Membrane Protein 1 in Oral Squamous Cell Carcinoma and its Correlation with Tumor Differentiation and Metastasis.Iran J Otorhinolaryngol. 2022:34(1): 3-8. Doi:10.22038/IJORL.2021.51683.2772

<sup>&</sup>lt;sup>1</sup>Department of Oral and Maxillofacial Pathology, School of Dentistry, Shiraz University of Medical Sciences, Shiraz, Iran. <sup>2</sup>Undergraduate Student, School of Dentistry, Shiraz University of Medical Sciences, Shiraz, Iran. \*Correspondence Author:

Department of Oral and Maxillofacial Pathology, School of Dentistry, Shiraz University of Medical Sciences, Shiraz, Iran. E-mail: dr.ranjbar60@yahoo.com

## Introduction

Oral cancers are considered one of the leading causes of death with an increasing incidence across the globe (1). The majority of oral cancers histologically originate from squamous cells of the epithelium and are categorized as oral carcinoma (OSCC) squamous cell (2). According to the World Health Organization reports, OSCC is the sixth and tenth most common cancer in men and women, respectively (3). Evaluations are made for early diagnosis and prevention of this deadly cancer to improve the achieved outcome. The conventional treatment methods for OSCC include surgery and radiation therapy. Treatment protocols of the advanced OSCC consist of surgical resection with postoperative radiotherapy (4-6). Despite the advances in diagnostic techniques and treatment, OSCC is a disorder with a high mortality rate, 30% regional or local recurrence, 25% distant metastasis, and a 5-year survival rate of 45-50% (2). Nowadays, diagnosis and treatment of OSCC are based on clinical and histopathological features (7). Recent studies in the field of molecular pathology have introduced more than 1,000 molecular biomarkers, which can demonstrate biological differences between cancers and predict patient outcomes (7,8). In this regard, molecular techniques, such as immunohistochemistry, have been suggested as a valuable tool for the quick diagnosis and management of OSCC (7).

Lysosome-associated membrane protein-1 (LAMP1) which belongs to the LAMP protein family was initially suggested as a protein of mature dendritic cells (CD208, DC-LAMP) (9). The LAMP1, which is also known as CD107a, is recognized to protect the lysosomal membrane integrity from intracellular proteolysis and maintain the lysosomal acidification (10,11). It has been proposed that the terminal glycan residue, sLeX, on LAMP-1 is involved in cellular adhesion, tumor invasion, and metastasis by binding to E-selectin-expressing endothelial cells (12,13). Although LAMP1 is primarily expressed in the endosome-lysosomal membrane of cells, it could be expressed in the plasma membrane (14,15). Several studies have pointed out that LAMP1 is overexpressed on the cell surface of highly metastatic tumor cells, suggesting the possible role of LAMP1 in cellcell adhesion and migration of tumor cells (15-17). The molecular analysis of LAMP1 expression has demonstrated that LAMP1 might play a biological role in the progression and development of different cancers, such as colorectal tumors, pancreatic carcinoma, ovarian cancer, breast cancer, and esophageal squamous cell carcinoma (ESCC) (18-22).

A previous study investigating the expression of LAMP1 in breast cancers exhibited a higher expression of this protein than corresponding non-cancerous tissues. The association between LAMP1 expression and clinicopathological features of breast cancer, such as histological grade and lymph node metastasis, highlighted that LAMP1 might be a prognostic marker in patients with breast cancer (18). Another investigation into the prognostic value of LAMP1 in esophageal squamous cell carcinoma illustrated the correlation of LAMP1 expression with tumor histological differentiation and patients' prognosis (21).

To the best of our knowledge, there is no research examining the association of LAMP1 expression with OSCC and clinicopathological factors. In light of the aforementioned issues, the present study aimed to assess the expression of this marker in OSCC, as well as its possible role as a diagnostic and prognostic marker.

## Materials and Methods

This cross-sectional study was conducted on 65 OSCC tissues from the archive of the Oral Pathology Department of Shiraz Dental School and a control group of 55 cases of normal oral epithelium adjacent to the lesions. Two pathologists reviewed all the samples. This study was reviewed and approved by the Medical Ethics Committee of Shiraz University of Medical Science (IR.SUMS.REC.1398.379). Informed consent was obtained from all patients. Firstly, the Hematoxylin and Eosin (H&E) slides of blocks were investigated, and the cases with a definite diagnosis and adequate cellular tissue were determined for Immunohistochemistry (IHC). The IHC staining was performed using the EnVision Labeled Peroxides System (DAKO. Carpentaria, CA, USA). The prepared sections with 4µ thickness were mounted on slides after deparaffinization and rehydration in graded alcohol. Non-specific binding sites were blocked with 3% hydrogen peroxide in methanol for 30 min. The sections were then incubated with the anti-LAMP1 antibody (Abcam, ab25245) at 4°C overnight. The normal tissues were stained with the same amount of the antibody used to stain tumoral tissues. The primary antibody was eliminated in the negative controls, while human lung tissue sections were prepared as a positive control for LAMP1. Brown membranous and cytoplasmic staining for LAMP1 was considered positive.

The slides were evaluated under a light microscope (Olympus CX31; Tokyo, Japan) at 400X magnification. The percent of LAMP1 positivity was evaluated as follows: 0, 0-19%; 1, 20-39%; 2, 40-59%, and 3, 60-100%. The intensity of LAMP1 staining was also evaluated as follows: 0= negative, 1=weakly positive, 2=moderately positive, and 3=strongly positive. The sum of the percentage and intensity scores was generated as the final LAMP1 staining score and determined as follows: <3 demonstrating low or no expression and  $\geq 3$  displaying high expression (18,23). The data were analyzed in SPSS software (version 20). Mann-Whitney U test was used to compare the expression of LAMP1 between OSCC tissues and normal tissues. The statistically significant differences between LAMP1 expression and clinicopathological parameters were assessed by the Chi-square test. A p-value less than 0.05 was considered statistically significant.

### Results

The patients consisted of 22 (33.9 %) females and 43 (66.1%) males with a mean age of

 $68.5\pm3.75$  years. The control group consisted of 28 (50.9%) females and 27 (49.1%) males with a mean age of  $45.6\pm1.75$  years. As illustrated by figures 1 and 2, LAMP1 expression was detected in the cytoplasm and membrane of the epithelial cells of OSCC. The LAMP1 positive expression was detected in 56.9% (37/65) of OSCC samples, compared to 14.5% (8/55) of non-cancerous tissue samples (Table 1).

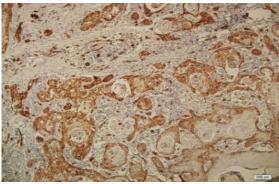

**Fig 1:** Cytoplasmic and membranous expression of LAMP1 in oral squamous cell carcinoma (200X)

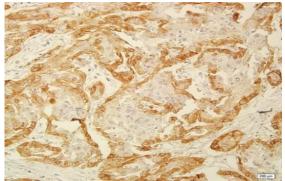

**Fig 2:** Cytoplasmic and membranous expression of LAMP1 in oral squamous cell carcinoma (400X)

Table 1: Immunohistochemica	l staining of LAMP1	protein in OSCC and norma	l tissue samples
<b>Lable II</b> Infinitationistochemieu	i stumming of Limit I	protein in obce und norma	i tibbue builipies

Samples (n)	LAMP1 exp	Davahua	
	Low or no expression N (%)	High expression N (%)	P-value
Normal tissue (55)	47 (85.5%)	8 (14.5%)	<0.001
OSCC (65)	28 (43.1%)	37 (56.9%)	< 0.001

Statistical analysis indicated that the LAMP1 expression level was significantly higher in OSCC samples, as compared to that in normal tissues (P<0.001).

Normal oral mucosa illustrated LAMP1 expression in the basal layer of epithelium (Figure 3).

The relationship between the LAMP1 expression and the clinicopathological features of patients was also evaluated.

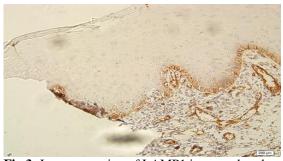

**Fig 3:** Low expression of LAMP1 in normal oral epithelium (200X)

As displayed in Table 2, increased LAMP1 expression is significantly correlated with histological grade (P=0.014) and tumor metastasis (P=0.014). Nonetheless, no significant relationship was also found between

the LAMP1 expression and other clinical features, such as gender, age, tumor size, as well as the tumor, nodes, and metastases (TNM) stages (P>0.05).

Variable	N (%)	Low or no expression N (%)	High expression N (%)	P. Value
Age >60 ≤60	40 (61.5) 25 (38.5)	19 (29.2) 9 (13.9)	21 (32.3) 16 (24.6)	0.362
Gender M F	43 (66.2) 22 (33.8)	18 (27.7) 10 (15.4)	25 (38.5) 12 (18.4)	0.782
Grade Well Moderate poor	22 (33.9) 27 (41.5) 16 (24.6)	15 (23.1) 8 (12.3) 5 (7.7)	7 (10.8) 19 (29.2) 11 (16.9)	0.014
Metastasis No Yes	48 (73.9) 17 (26.1)	25 (38.5) 3 (4.6)	23 (35.4) 14 (21.5)	0.014
TNM I+II III+IV	46 (70.8) 19 (29.2)	21 (32.3) 7 (10.8)	25 (38.5) 12 (18.4)	0.514
Tumor size T1+T2 T3+T4	37 (56.9) 28 (43.1)	17 (26.1) 11 (17)	20 (30.8) 17 (26.1)	0.591

Table 2: Association of LAMP1 expression with clinicopathologic characteristics in OSCC

### Discussion

The OSCC is associated with genetic changes due to the absence of cellular growth control and differentiation mechanism (2). Molecular markers can play a crucial role in the prediction of tumor aggressiveness (4,5).

The identification of these biological markers, such as LAMP1, increases the ability of the clinical staging system to estimate the prognosis and progression of OSCC. The LAMP1 is a highly glycosylated type 1 transmembrane protein with a large luminal domain (11). An increased expression of LAMP1 has been demonstrated on cells involved in invasive functions, such as natural killer cells, activated cytotoxic T lymphocytes, macrophages, and platelets (15-17). In the current study, the overexpression of LAMP1 was observed in OSCC, compared to the normal tissues (P<0.001), signifying the role of LAMP1 in the carcinogenesis of OSCC. The results of the present research were in agreement with those of the previous studies illustrating the overexpression of LAMP1 in ovarian cancers and breast tumors, compared to non-cancerous samples (18,22).

Moreover, the current study revealed that the expression of LAMP1 was significantly associated with histopathological grading and metastasis of tumors. The lower degree of histological differentiation results in higher levels of LAMP1 expression. In accordance with our results, the findings of some studies have pointed to the association between

#### LAMP1 Expression in Oral Squamous Cell Carcinoma

LAMP1 expression and the clinicopathological features of tumors, including histological grade and metastasis (18,21-23).

A previous study on the immunohistochemical expression of LAMP1 in ESCC suggested that the LAMP1expression was significantly associated with degrees of tumor histological differentiation (23). Another investigation into the expression of LAMP1 in breast cancer revealed the correlation between LAMP1 expression levels and the histological grade of tumors (18). The correlation between LAMP1 expression and cell differentiation was previously reported. Another study pointed to the upregulation of LAMP1 and several lysosomal enzymes during the differentiation of keratinocytes. Based on the results of the mentioned study, the concomitant increase of LAMP1, as well as galectin 3-and -7, with keratinocyte confluence may reflect a possible role in epidermal differentiation (24, 25). Therefore, it is supposed that lysosome and their ingredient are involved in epidermal differentiation.

Furthermore, the finding of the current study signified the association between LAMP1 expression and the metastatic potential of OSCC. The cell surface expression of LAMP1 has been demonstrated to be correlated with the metastatic function of human colon carcinoma. ESCC, and breast carcinoma (12,18,23). According to the results of a previous study, the decreased metastasis of melanoma cells to the lung was observed by the downregulation of LAMP1 expression (26,27). It has been pointed out that purified LAMP1 binds to extracellular matrix (ECM) and basement membrane (BM) components, such as fibronectin, laminin, collagen-I, and IV (28). On the cytoplasmic end, LAMP1 demonstrated an interaction with ezrin which acts as a linker between the actin cortical cytoskeleton and different proteins. This might influence cellular properties that are important for motility (29-31). It has been also proposed that LAMP1 facilitates the metastasis of cancers by acting as a ligand for galectin 3 and can increase translocation to the cell membrane (32).

To the best of our knowledge, it is the first report revealing the expression of LAMP1, which plays a prognostic role in OSCC. Among the notable limitation of the present study, we can refer to the use of normal epithelium adjacent to the tumoral tissue as a control group. In this regard, further studies are recommended to gain a better understanding of the molecular mechanism of LAMP1 in the pathogenesis of OSCC.

## Conclusion

As evidenced by the results of the present study, the expression of LAMP1 was associated with tumor histological differentiation and metastasis. Therefore, LAMP1 might be used as a novel marker in patients with OSCC.

## **Acknowledgments**

The authors thank the Vice-Chancellery of Shiraz University of Medical Sciences for supporting this research (Grant #97-01-03-16872). This article was extracted from a thesis submitted by Maryam Jamshidi for partial fulfillment of the Doctor of Dental Surgery degree. The authors are grateful to Dr.T. Heydari from the Health Policy Research Center, for statistical analysis.

## References

**1.** Jerjes W,Upile T, Petrieetal A, Riskalla A, Hamdoon Z, Vourvachis M. Clinico pathological parameters, recurrence, locoregional and distant metastasis in 115 T1-T2 oral squamous cell carcinoma patients. Head & Neck Oncology. 2010;9(2010).

**2.** Barnard NA, Scully C, Eveson JW, Cunningham S, Porter SR. Oral cancer development in patients with oral lichen planus. J Oral Pathol Med.1993;22(9):421-4.

**3.** Pfister DG, Spencer S, Brizel DM. Burtness B, Busse PM, Caudell JJ. Head and neck cancers. version 1. J Natl Compr Canc Netw. 2014;12(10):1454-87.

**4.** Perez-Sayans M, Somoza-Martin JM, Barros-Angueira F, Reboiras-López MD, Gándara Rey JM, García-García A. Genetic and molecular alterations associated with oral squamous cell cancer (review). Oncol Rep.2009;22(6):1277-82.

**5.** Markopoulos AK. Current aspects on oral squamous cell carcinoma. Open Dent J. 2012;6: 126-30.

**6.** Simard EP, Torre LE, Jemal A. International trends in head and neck cancer incidence rates: differences by country, sex and anatomic site. Oral Oncol. 2014;50(5):387-403.

7. Mardani M, Andishe Tadbir A, Ranjbar MA, Khademi B, Fattahi MJ, Rahbar A. Serum Endostatin Levels in Oral Squamous Cell Carcinoma. Iran J Otorhinolaryngol. 2018; 30(98): 125-30. **8.** Sahibzada HA, Khurshid Z, Khan RS, Naseem M, Siddique KM, Mali M, et al. Salivary IL-8, IL-6 and TNF- $\alpha$  as potential diagnostic biomarkers for oral cancer. Diagnostics. 2017; 7(2).

**9.** Lu M, Zhu H, Wang X. LAMP1 expression is associated with malignant behaviours and predicts unfavourable prognosis in laryngeal squamous cell carcinoma. Pathol. 2016;48: 684-90.

**10.** Tan KP, Ho MY, Cho HC, Yu J, Hung JT, Yu AL. Fucosylation of LAMP-1 and LAMP-2 by FUT1 correlates with lysosomal positioning and autophagic flux of breast cancer cells. Cell Death and Disease. 2016;7 8):e2347.

**11.** Saftig P, Klumperman J. Lysosome biogenesis and lysosomal membrane proteins: trafficking meets function. Nat Rev Mol Cell Biol. 2009;10(9):623-35.

**12.** Saitoh O, Wang WC, Lotan R, Fukuda M. Differential glycosylation and cell surface expression of lysosomal membrane glycoproteins in sublines of a human colon cancer exhibiting distinct metastatic potentials. J Biol Chem. 1992;267(15):5700–11.

**13.** Cohnen A, Chiang SC, Stojanovic A, Schmidt H, Claus M, Saftig P, et al. Surface CD107a/LAMP-1 protects natural killer cells from degranulationassociated damage. Blood. 2013;122(8):1411-8

**14.** Parkinson-Lawrence EJ, Dean CJ, Chang M, Hopwood JJ, Meikle PJ, et al. Immunochemical analysis of CD107a (LAMP-1). Cell Immunol. 2005; 236(1-2):161-6.

**15.** Kannan K, Stewart RM, Bounds W, Carlsson SR, Fukuda M, Betzing KW, et al. Lysosome-associated membrane proteins h-LAMP1 (CD107a) and h-LAMP2 (CD107b) are activation-dependent cell surface glycoproteins in human peripheral blood mononuclear cells which mediate cell adhesion to vascular endothelium. Cell Immunol. 1996; 171(1):10-9.

**16.** Agarwal AK, Gude RP, Kalraiya RD. Regulation of melanoma metastasis to lungs by cell surface Lysosome Associated Membrane Protein-1 (LAMP1) via galectin-3.Biochem Biophys Res Commun. 2014; 449(3):332-7.

**17.** Sook Seol H, Akiyama Y, Shimada S, Jin Lee H, Kim T, Chun S, et al. Epigenetic silencing of microRNA-373 to epithelial-mesenchymaltransition in non-small cell lung cancer through IRAK2 and LAMP1axes. Cancer Letters. 2014;353(2):232-41.

**18.** Wang Q, Yao J, Jin Q, Wang X, Zhu H, Huang F, et al. LAMP1 expression is associated with poor prognosis in breast cancer. Oncol Lett. 2017;14(4):4729-35. doi: 10.3892/ol.2017.6757.

**19.** Furuta K, Ikeda M, Nakayama Y, Nakamura K, Tanaka M, Hamasaki N, et al. Expression of lysosome-associated membrane proteins in human colorectal neoplasms and inflammatory diseases. Am J Pathol. 2001;159(2):449-55.

**20.** Kunzli BM, Berberat PO, Zhu ZW, Martignoni M, Kleeff J, Tempia-Caliera AA, et al. Influences of the lysosomal associated membrane proteins (Lamp-1, Lamp-2) and Mac-2 binding protein (Mac-2-BP) on the prognosis of pancreatic carcinoma. Cancer. 2002;94(1):228-39.

**21.** Wang W, Zhang Y, Xu Y, Zhang X, Ma M, Zhang G, et al. Prognostic value of LAMP1 in surgically resected esophageal squamous cell carcinoma. Transl Cancer Res. 2018;7(2):347-52.

**22.** Yunzhao Xu, Xuemin Cao, Shu Zhang, Yuquan Zhang, Zongji Shen. High expression of LAMP1 as a prognostic marker in patients with epithelial ovarian cancer. Int J Clin Exp Pathol. 2017;10(8):9104-11.

**23.** Huang J, Li L, Liu J, Yu J, Wu X, Xu Y, et al. Altered expression of lysosomal associated membrane protein 1 in esophageal squamous cell carcinoma. Pathol Res Pract. 2017;213(8):938-42.

**24.** Sarafian V, Jans R, Poumay Y. Expression of lysosome associated membrane protein 1 (Lamp-1) and galectins in human keratinocytes is regulated by differentiation. Arch Dermatol Res. 2006;298(2): 73-81.

**25.** Krzeslak A, Lipinska A. Galectin-3 as a multifunctional protein. Cell Mol Biol Lett. 2004; 9(2):305-28.

26. Krishnan V, Bane SM, Kawle PD, Naresh KN and Kalraiya RD: Altered melanoma cell surface glycosylation mediates organ specific adhesion and metastasis via lectin receptors on the lung vascular endothelium. Clin Exp Metastasis. 2005;22(1):11-24.
27. Agarwal AK, Kalraiya RD. Glycosylation regulates the expression of Lysosome Associated Membrane Protein-1 (LAMP1) on the cell surface. J Biosci Technol. 2014;5(3):556-63.

**28.** Laferté S, Dennis JW. Glycosylation-dependent collagenbinding activities of two membrane glycoproteins in MDAY-D2 tumor cells. Cancer Res. 1988;48(17): 4743-8.

**29.** Federici C, Brambilla D, Lozupone F, Matarrese P, de Milito A, Lugini L, et al. Pleiotropic function of ezrin in human metastatic melanomas. Int J Cancer. 2009;124(12):2804-12.

**30.** Bretscher A, Edwards K, Fehon RG. ERM proteins and merlin: integrators at the cell cortex. Nat Rev Mol Cell Biol. 2002;3(8):586-99.

**31.** Neisch AL, Fehon RG. Ezrin, radixin and moesin: key regulators of membrane–cortex interactions and signaling. Curr Opin Cell Biol. 2011;23(4):377-82.

**32.** Agarwal AK, Srinivasan N, Godbole R, More SK, Budnar S, Gude RP, et al. Role of tumor cell surface lysosome-associated membrane protein-1 (LAMP1) and its associated carbohydrates in lung metastasis. J Cancer Res Clin Oncol. 2015;141(9):1563-74.