Iranian Journal of Otorhinolaryngology, Vol.34(5), Serial No.124, Sep-2022



Middle Ear Primary Oncocytic Schneiderian Papilloma: A Case Report

Mohamad Reza Afzalzadeh¹, Shirin Taraz Jamshidi²,*Zahra Zohani³

Abstract

Introduction:

Chronic otitis media is a significant health problem, but middle ear and mastoid neoplasms, either benign or malignant, are extremely rare.

Case Report:

Here is a report from a 51-year-old female who presented persistent otorrhea with an aural polyp. The patient was operated on with the probable diagnosis of cholesteatoma. During surgery, a fragile mass was discovered, and histopathologic examination reported the diagnosis of a primary oncocytic Schneiderian papilloma. Microscopically it has pseudostratified epithelium of columnar cell epithelium with eosinophilic granular cytoplasm and hyperchromatic nuclei. The treatment of choice for Schneiderian papillomas is complete surgical removal.

Conclusions:

Although very rare, oncocytic Schneiderian papilloma should be considered a differential diagnosis of ear neoplasms such as auditory canal polyps.

Keywords:

Middle ear, Oncocytic, Papilloma, Schneiderian.

Received date: 12 Jan 2022 Accepted date: 09 May 2022

Department of Pathology, School of Medicine, Mashhad University of Medical Sciences, Mashhad, Iran. E-mail: Zohaniz971@mums.ac.ir

^{*}Please cite this article; Afzalzadeh MR, Taraz Jamshidi S, Zohani Z. Middle Ear Primary Oncocytic Schneiderian Papilloma: A Case Report. Iran J Otorhinolaryngol. 2022:34(5): 271-274. Doi: 10.22038/IJORL.2022.61033.3142

¹Sinus and Surgical Endoscopic Research Center, Faculty of Medicine, Mashhad University of Medical Sciences, Mashhad, Iran.

²Cutaneous Leishmaniosis Research Center, Mashhad University of Medical Sciences, Mashhad, Iran.

³Department of Pathology, School of Medicine, Mashhad University of Medical Sciences, Mashhad, Iran.

^{*}Corresponding Author:

Introduction

Schneiderian papilloma is a benign neoplasm of the sinonasal respiratory mucosa. Most cases are seen in adults, but can also occur in children.

There are three distinct clinicopathologic variants of Schneiderian papilloma: exophytic, inverted, and oncocytic.

Oncocytic papilloma is the least common and usually, occurs in the sinonasal area, although it is rarely reported in the middle ear (1).

Here we prepared a report from a primary, middle ear oncocytic Schneiderian papilloma as an educational example and a reminder to consider it a differential diagnosis of auditory canal polyps.

Case Report

A 51-year-old woman complained of a polypoid lesion in the external auditory canal. She suffered from purulent otorrhea nonresponsive to medical treatment and hearing difficulty in the last 12 months. Otomicroscopy showed a bulky polypoid tissue blocking the canal completely and therefore obscuring the tympanic membrane (Fig.1).

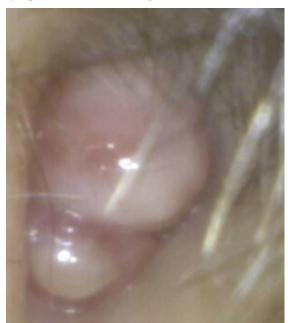

Fig 1: Otoscopy showing the polypoid tissue occupying the external auditory canal

Computed tomography scan of temporal bone showed a soft tissue density in the external, middle ear, and mastoid with the destruction of ossicles and mastoid air cells and lateral cortex of mastoid (Fig.2).

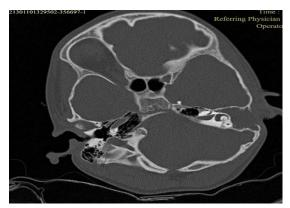

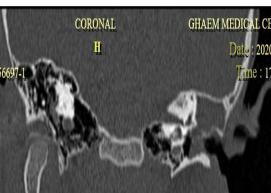

Fig 2: A- Axial temporal computed tomography scan illustrating soft tissue density in left middle ear that coalesces the mastoid cells and erodes the lateral cortex of mastoid B- Coronal temporal computed tomography scan illustrating soft tissue density in middle ear and middle external auditory canal.

The patient was operated with the probable diagnosis of cholesteatoma. Mastoidectomy was performed, and, fragile hemorrhagic tissue was found in the mastoid antrum and middle ear with the destruction of ossicles. The canal wall down approach was chosen for eradication of infection. Histologic diagnosis was reported to be inverted oncocytic Schneiderian papilloma.

The postoperative course was good with unremarkable two-week, three-, and six-month follow-ups. The nasal endoscopy was normal with no remarkable lesion. The cavity was clear of pathology six months after surgery, and no recurrence was detected.

Discussion

The external auditory canal polyp in a patient, with chronic otitis media is approached as cholesteatoma until proven otherwise. The patient in this case report had an aural polyp and a history of otorrhea for ten years with a CT scan diagnosis of cholesteatoma. We performed surgery without previous biopsy as routine, and

surprisingly the histologic result was oncocytic Schneiderian papilloma of the middle ear.

Ear polyps are granular tissues usually found at the connection of cholesteatoma and bone. However. other ear lesions. malignancies, may also appear as a mass of the external auditory canal. So, this is not that oncocytic surprising Schneiderian papilloma was not considered the initial diagnosis. Schneiderian papilloma is an unusual diagnosis, estimated at an annual rate of 2.3 per 100,000 people (2). A total of 58 cases of otologic involvement have been described in the literature (including our case). The oncocytic subtype is a rare neoplasm in the sinonasal area. The prevalence was 6% of all Schneiderin papillomas (3).

Formerly, only one case of oncocytic Shneiderian papilloma of the middle ear was reported (4).

Direct spread through the Eustachian tube seems to be the main cause of this disease (5). Two other theories are abnormal embryonic migration of the ectopic Schneiderin membrane into the middle ear mucosa and stimulation of chronic otitis media resulting in development of Schneiderian mucosa (6-9). These theories could also be suggested for oncocytic subtypes originating in the middle ear. Macroscopically, Oncocytic Schneiderian papillomas are papillary or polypoid lesions with a red to brown color. Microscopically, they have multilayered columnar epithelial cells with exophytic or endophytic growth patterns and are composed of eosinophilic and cytoplasm, vesicular granular hyperchromatic nuclei. and often inconspicuous nucleoli (Fig.3).

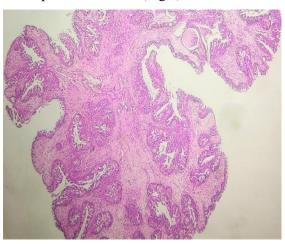

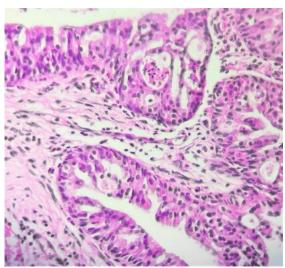

Fig 3: Microscopic view of oncocytic schneiderian papilloma. A-predominantly endophytic epithelial growth pattern. B-high magnification shows epithelial proliferation consisting of oncocytic cylindrical cells with abundant eosinophilic and granular cytoplasm, intraepithelial mucin filled cysts with neutrophilic microabscess.

Epithelial cells may have cilia. This lesion may have intraepithelial mucin-filled cysts with neutrophilic microabscess. The stromal component may be myxoid to fibrous with infiltration of inflammatory cells and variable degrees of vascularity (10).

The treatment of all Schneiderian papilloma is complete surgical removal, including the adjacent non-involved mucosa. Oncocytic and inverted subtypes may undergo malignant transformation. The incidence of this phenomenon for oncocytic variants ranges from 4% to 17% (11). Schneiderian papillomas in the ear and temporal bone are at greater risk for malignant transformation (33%) than papillae exclusively in the sinus area (2-8%) (12).

Conclusion

Although incidence in the middle ear is rare, oncocytic Schneiderian papilloma should be assumed as a differential diagnosis of middle ear neoplasms.

References

- Vorasubin N, Vira D, Suh JD, Bhuta S, Wang MB. Schneiderian papillomas: comparative review of exophytic, oncocytic, and inverted types. Am J Rhinol Allergy. 2013; 27(4):287-92.
 Nudell J, Chiosea S, Thompson LDR. Carcinoma
- **2.** Nudell J, Chiosea S, Thompson LDR. Carcinoma ex-Schneiderian papilloma (malignant transformation): a clinicopathologic and immuno-

- phenotypic study of 20 cases combined with a comprehensive review of the literature. Head Neck Pathol. 2014;8(3):269-86.
- **3.** Nwaorgu OG, Onakoya PA. Inverted papilloma of the nose and paranasal sinuses: a fifteen-year review. Afr J Med Med Sci. 2002;31(3):191-4.
- **4.** Fu Z-M, Zhao L-P, Guo Y-Y, Guan G-F. A Rare Instance of Primary Oncocytic Schneiderian Papilloma of Middle Ear and Eustachian Tube With a Combined Trans Oto and Nasal Approach Resection. Journal of Craniofacial Surgery. 2020; 31.(2)
- **5.** Stone DM, Berktold RE, Ranganathan C, Wiet RJ. Inverted Papilloma of the Middle Ear and Mastoid. Otolaryngology—Head and Neck Surgery. 1987; 97(4):416-8.
- **6.** Kaddour HS, Woodhead CJ. Transitional papilloma of the middle ear. The Journal of Laryngology & Otology. 2007;106(7):628-9.
- **7.** Roberts WH, Dinges DL, Hanly MG. Inverted Papilloma of the Middle Ear. Annals of Otology, Rhinology & Laryngology. 1993;102(11):890-2.

- **8.** Schaefer N, Chong J, Griffin A, Little A, Gochee P, Dixon N. Schneiderian-Type Papilloma of the Middle Ear: A Review of the Literature. Int Surg. 2015; 100(6):989-93.
- 9. Shen J, Baik F, Mafee MF, Peterson M, Nguyen QT. Inverting Papilloma of the Temporal Bone: Case Report and Meta-Analysis of Risk Factors. Otology & Neurotology. 2011;32.(7)
- **10.** Fletcher CD. Diagnostic histopathology of tumors: 2-volume set with CD-ROMs: Elsevier Health Sciences; 2007.
- **11.** Bishop JA. OSPs and ESPs and ISPs, Oh My! An Update on Sinonasal (Schneiderian) Papillomas. Head Neck Pathol. 2017;11(3):269-77.
- **12.** Thompson LDR. Middle Ear and Temporal Bone Papilloma: A Clinicopathologic Study and Comprehensive Literature Review of 57 Cases. Head Neck Pathol. 2021.