Case Report

Iranian Journal of Otorhinolaryngology, Vol.35(6), Serial No.131, Nov-2023



A Rare Case of Solitary Fibrosus Tumor (SFT) of the Nasal Septum

Davide Burrascano¹, Salvatore Dolores¹, *Angelo Immordino¹, Francesco Lorusso¹, Francesco Dispenza¹, Federico Sireci¹

Abstract

Introduction:

Solitary fibrous tumor (SFT) is a rare mesenchymal tumor that usually arises from the pleura but can also occur in extrapleural sites, such as the sinonasal region. It causes aspecific symptoms, including nasal obstruction and discharge, postnasal drip, anosmia, epistaxis, and headache. It may be difficult to distinguish these symptoms from those caused by other mesenchymal lesions that usually occur in this site, especially when the tissues undergo iatrogenic damage following surgical removal.

Case Report:

This case report shows a rare right nasal septal solitary fibrous tumor, which was surgically removed using a trans-nasal endoscopic technique. For the first time, the mass was decomposed by a plasma blade, and the implant site was treated by performing a subperiosteal removal of septal mucosa and cartilage. Histopathological examination confirmed the diagnosis of solitary fibrous tumor. Follow-up at three, six, and twelve months showed no signs of relapse.

Conclusions:

Sinonasal SFT is unusual, and it may be difficult to distinguish it from other mesenchymal lesions in this site. In the literature, cases treated with CO_2 laser are usually described; however, due to the high cutting temperatures, this can cause thermal damage of the tissues, making histopathological diagnosis difficult. The plasma blade uses pulsed radiofrequency, creating an effective cutting edge while the blade stays near body temperature. Therefore, this device results in atraumatic, scalpel-like cutting sensitivity and electrosurgical-like hemostasis, with minimal bleeding and tissue injury. Its use could, therefore, help both the surgeon in obtaining surgical radicality and the pathologist in the correct histologic classification.

Keywords:

Solitary fibrosus tumor; nasal tumors; differential diagnosis; nasal surgery; plasma blade.

Received date: 02 Jul 2023 Accepted date: 13 Nov 2023

*Corresponding author:

^{*}Please cite this article; Burrascano D, Dolores S, Immordino A, Lorusso F, Dispenza F, Sireci F. A Rare Case of Solitary Fibrosus Tumor (SFT) of the Nasal Septum. Iran J Otorhinolaryngol. 2023:35(6):329-334. Doi: 10.22038/IJORL.2023.72285.3450

¹Department of Biomedicine, Neuroscience and Advanced Diagnostics, AOUP Paolo Giaccone, University of Palermo, Via del Vespro, 133, 90127 Palermo, Italy.

Department of Biomedicine, Neuroscience and Advanced Diagnostics, AOUP Paolo Giaccone, University of Palermo, Via del Vespro, 133, 90127 Palermo, Italy. E-Mail: angelo.immordino182@gmail.com

Introduction

Extrapleural solitary fibrous tumors (SFTs) are rare submesothelial fibroblast-like mesenchymal tumors that typically arise from the parietal or visceral pleura and exhibit intermediate biological behavior. They may also develop in extrapleural sites of mesenchymal origin, including the peritoneum, mediastinum, lung, nose and paranasal sinuses, larynx and parapharyngeal space, intra- and epidural spaces, orbit, thyroid, and upper airways.

SFTs have low sex predilection (M:F=5:4) and present clinically in the 5th-6th decades of life with aspecific symptoms or symptoms related to space-occupying masses. Sinonasal SFTs usually arise from the lateral wall of the nasal fossa and ethmoid sinus, and patients show most frequently with nasal obstruction. Other symptoms may include nasal discharge, epistaxis, anosmia, postnasal drip and headache (1).

Although the etiology remains unknown, recent evidence suggests that a NAB2-STAT6 gene fusion due to a paracentric inversion on chromosome 12q13 is involved in SFTs' pathogenesis. The NAB2-STAT6 gene encodes a chimeric protein that activates ERG1 and appears to deregulate ERG1-dependent target genes (2,3).

SFTs share a similar growth pattern with haemangiopericytomas (HPCs) and can be classified as HPC-like neoplasms. Three groups of HPC-like neoplasms can be identified: non-HPC neoplasms, which occasionally display HPC-like features (e.g., synovial sarcoma); lesions with clear evidence of myoid/pericytic differentiation (true HPCs); and fibrous-tocellular SFTs and related lesions such as giant cell angiofibromas and lipomatous HPCs (4).

Immunohistochemical expression of STAT6 can support in the diagnosis and differentiation of SFTs from other spindle cell lesions in this site. However, sinonasal SFTs are unusual and can be difficult to distinguish from other mesenchymal lesions, especially when the tissues undergo iatrogenic damage following surgical removal (5,6).

This case report shows a rare right nasal septal solitary fibrous tumor which was surgically removed by using for the first time a plasma blade through a transnasal endoscopic technique.

Case Report

A 60-year-old male patient presented to our ENT unit with a complaint of a 30-year-history of right-sided nasal obstruction, anosmia, rhinorrhoea, postnasal drip, and frontal headache, as well as bilateral epiphora for 5 years. He had no history of nasal bleeding or vision disorders. His medical history included GERD, systemic arterial hypertension, left leg deep vein thrombosis, migraine, osteoporosis, and skin melanoma. Nasal endoscopy revealed a large, lobulated tumor with a hard consistency that originated from the nasal septum of the right nasal cavity and extended from the nasal vestibule to the ipsilateral choana.

Computed Tomography (CT) scans showed an oval mass with lobulated margins, parenchymatous density, which displaced the nasal septum to the left, the right nasal wall to the right, the right ethmoid cells superiorly, the unciform process, and the right lamina papyracea superoexternally, which it was in continuity with (Fig. 1).

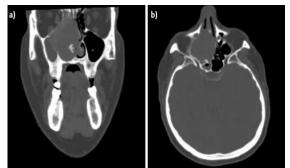

Fig 1: a) CT image of the SFT in coronal section, b) CT image of the SFT in axial section.

On Magnetic Resonance Imaging (MRI), the tumor appeared uneven intensity, mainly medium-low with hypointense and hyperintense components in T1, mainly low with hyperintense components in T2 and STIR (Fig. 2a and 2b).

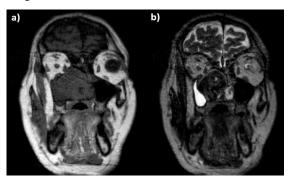

Fig 2: a) T1 weighted MRI, b) T2 weighted MRI.

A preoperative biopsy was performed under local anesthesia, and the histological examinations correlated the mass with an antrochoanal polyp.

The patient underwent general anesthesia for transnasal endoscopic removal of the tumor. The attachment was suspected to be in the septal region, and therefore, we started disassembling the tumor by using a plasma blade. The insertion was identified and a subperiosteal removal of the septal mucosa was performed. An additional adherence area was found posteroinferiorly at the level of the choanal border, which was eliminated by bipolar forceps. During the surgical procedure, it was necessary to cauterize the septal branch of the sphenopalatine artery (7). Finally, uncinectomy and media antrostomy were performed, and a nasal packing was placed in the nasal cavity. The packing was removed two days later (8). The final histology examination, performed by two different pathologists, revealed a homogeneous proliferation of cells that spindle alternated between hypercellular and less cellular areas with collagenized stroma. characterized by occasional mitoses (Figure 3).

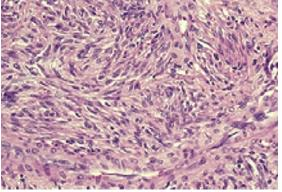

Fig 3: microscopic features of the tumor (100x)

The immunohistochemistry testing revealed that neoplastic cells exhibited positivity for vimentin, CD34, and CD99. The diagnosis of SFT was confirmed, and examination of the margin revealed complete removal of the tumor. The patient underwent follow-up examinations at 3, 6, 12, and 24 months and remained free of disease. The patient was discharged and it was recommended to perform saline nasal irrigation. After oncology counselling. adjuvant radiotherapy or chemotherapy was not performed because the

margins were free and the histotype had an indolent course. Figure 4 shows preoperative (a) and two years postoperative (b) nasal endoscopy.

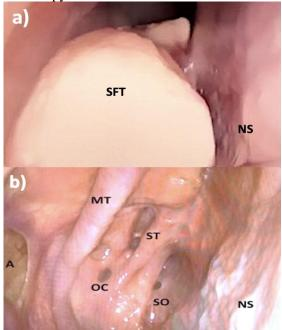

Fig 4: a) preoperative nasal endoscopy: SFT entirely occupying the right nasal fossa. SFT, Solitary fibrous tumor; NS, Nasal septum. b) Two years postoperative nasal endoscopy: absence of recurrence in the nasal nostril. A, Antrostomia; MT, Middle Turbinate; OC, Onodi Cell; Superior Turbinate;SO,SphenoidOstium; NS, Nasal Septum.

Discussion

Benign tumors of the sinonasal tract can be categorized into several groups depending on their histological nature, including fibroosseous, neural, hamartomatous, odontogenic, vascular, and inverted papilloma (9). Malignant tumors account for only 35% of all head and neck neoplasms (10-13). The most common sinonasal malignancies are primary epithelial malignancies, followed by non-epithelial malignancies (14,15).

However, extrapleural SFTs belong to tumors with borderline behavior and low malignant potential of soft tissue. SFTs are submesothelial, fibroblast-like mesenchymal tumors that typically develop in the parietal or visceral pleura. However, they can also be found in extrapleural sites such as the peritoneum, mediastinum, lung, nose and paranasal sinuses. epiglottis and parapharyngeal space, intra- and epidural space, orbit, thyroid, and upper airway.

The incidence is higher in the 5th-6th decade of life, and the most affected sex is male. Symptoms are usually aspecific or related to the space-occupying mass and most often lead to unilateral nasal obstruction. MRI shows a hypoor isointense mass at T1 weighing and hypo- or hyperintense at T2 weighing, with heterogeneous enhancement after contrast (16). Immunohistochemically, **SFTs** are characterized by CD34 expression. According to WHO, the criteria for defining a malignant

case, include hypercellularity, increased mitoses (>4 mitoses per 10 high-power fields), cytologic atypia, tumor necrosis, and/or infiltrating margins (5). The most important prognostic factor is the resectability of the lesion (17,18). Only nine cases of SFT in the sinonasal tract have been described in the literature. If we consider only those with an implantation base at the level of the nasal septum, the number of cases drastically reduces (Table 1).

Authors	Year	Age	Sex	Site of implantation	Surgical Approch
Cavaliere et al. (16)	2020	55	8	Anteriorsuperior region of the nasal septum.	Removed the tumor, achieving mucosal flap with submuchoperichondrium incision.
Rizzo et al. (19)	2015	26	8	Not specified.	Embolization; endoscopic piecemeal resection of the mass; resection of the periosteum of the bones that
					the tumor contacted.
Fujikura et al. (20)	2012	37	Ŷ	Superior turbinate.	Endoscopic resection of the superior turbinate.
		33	Ŷ		
Janjua et al. (21)	2011	36	3	Not specified.	Endoscopic resection.
		41	3		Endoscopie resection.
		41	0		
					Endoscopic resection with
Eloy et al. (22).	2006	26	Ŷ	Not specified.	opening of the air cell compartments of right ethmoid sinus and middle turbinectomy.
Hicks et al. (23)	2004	31	Ŷ	Dura of the anterior cranial fossa.	Transcranial approach, with bicoronal skin flap and subfrontal extradural exposure
					(Local anesthesia)
Konstantinidis et al. (24)	2003	47	Ŷ	Caudal end of the left inferior turbinate.	Excised en block with the caudal end of the inferior
				turomate.	turbinate

Table 1: Sinonasal SFT cases in literature, their implantation site and surgical approach

In all the cases described in the literature, the patients complained of unilateral nasal obstruction. The diagnostic procedure included endoscopic examination, imaging tests (CT and/or MRI), and preoperative biopsy.

The surgical approach was a complete endoscopic transnasal excision, except in one case (Rizzo et al.) where it was preceded by embolization due to the high vascularity of the mass (19).

In our case, the patient had benign histological criteria (i.e. hypocellularity, low number of mitoses - <4 mitoses per 10 high-power fields - absence of cytologic atypia, tumor necrosis,

and/or infiltrating margins), and therefore, surgery without chemo-radiotherapy was the treatment of choice. Figure 3 shows the microscopic features of the tumor. We performed an endoscopic resection of the mass with excision of its attachment to the mucoperichondrium with cartilage. However, an accurate differential diagnosis between SFT and a metastasis/recurrence of melanoma was required because the patient had a history of skin melanoma.

In fact, especially in metastases, melanoma can lose melanocyte lineage-specific markers, presenting with an unusual morphology and

Subperiosteal Removal by Plasma Blade

immunohistochemical characteristics similar to those typical of SFTs.

Bekers et al. reported two cases of SFT-like melanoma in two women with distant metastasis several years after primary surgery. In both cases, the metastasis/recurrence showed positivity to CD99 and CD34, negativity to typical melanocyte markers (S-100, HMB-45, MART, Tyrosinase, and SOX-10), and morphological differences from the primary tumor. In these situations, the most useful tool is PCR study of mutations for BRAF, NRAS, KIT, GNAQ, and GNA11 that confirm the diagnosis of recurrent/metastatic melanoma (25). The study by Sireci et al. retrospectively analyzed the database of two University Hospitals (Genova and Palermo) on the type of treatment given to sinonasal tumors from 2012 to 2020. A cohort of 32 patients with tumors of the nasal septum was detected. A total of 28 (87.5%) cases were benign neoplasms, and four (12.5%) cases were malignant tumors. The study showed that in cases of benign tumors of epithelium or stroma, the surgical approach chosen was resection of mucoperichondrium/ periostium. In all malignant tumors, resection of all layers of the nasal septum was performed. In the case of relapsing benign tumors with malignant foci. and with underlying hyperostosis, like our case of SFT. mucoperichondrium/ periostium with cartilage/ bone was resected (26).

In the case described, we preferred the endoscopic transnasal approach and the "disassembling technique," which consists of the anatomical-oriented decomposition of the mass to find the exact point of origin (27).

Conclusion

The literature describes cases in which the tumor mass resection was performed by using a CO_2 laser fiber. However, this procedure causes high thermal energy with possible damage of the tissue, such as shrinkage and carbonization of the margins leading to difficult pathological examination. In our case, for the first time, we used a plasma blade for the decomposition of the mass. The plasma blade uses pulsed radiofrequency to generate a plasma-mediated discharge along the exposed rim of an insulated blade, creating an effective cutting edge while the blade stays near body temperature therefore, this device results in atraumatic, scalpel-like

cutting sensibility and electrosurgical-like hemostasis, with minimal bleeding and tissue injury. The presence of SFT in the sinonasal region is a rare occurrence and can cause aspecific symptoms. Due to its intermediate behavior and unpredictability, an extended surgical approach is necessary, using the disassembling technique to identify the implantation site of the mass. It is also crucial to differentiate SFTs from skin melanoma metastasis, especially in patients with a history of this skin lesion. For tumors with an implant base on the nasal septum, the extent of resection is critical, with a multilayer approach for malignant cases and a mucoperichondrium/ periostium with cartilage/ bone in benign cases with malignant foci. In these cases, the plasma blade could be a viable alternative to laser CO₂ fiber, providing effective cutting with minimal tissue damage and helping both the surgeon in obtaining surgical radicality and the pathologist in the correct histologic classification.

References

1. Dispenza F, Immordino A, De Stefano A, Sireci F, Lorusso F, Salvago P, Martines F, Gallina S. The prognostic value of subjective nasal symptoms and SNOT-22 score in middle ear surgery. American Journal of Otolaryngology. 2022 Jul 1;43(4): 103480.

2. Chmielecki J, Crago AM, Rosenberg M, O'Connor R, Walker SR, Ambrogio L, Auclair D, McKenna A, Heinrich MC, Frank DA, Meyerson M. Whole-exome sequencing identifies a recurrent NAB2-STAT6 fusion in solitary fibrous tumors. Nature genetics. 2013 Feb;45(2):131-2.

3. Robinson DR, Wu YM, Kalyana-Sundaram S, et al. Identification of recurrent NAB2-STAT6 gene fusions in solitary fibrous tumor by integrative sequencing. Nat Genet. 2013;45(2):180-185. doi:10. 1038/ng.2509

4. Gengler C, Guillou L. Solitary fibrous tumour and haemangiopericytoma: evolution of a concept. Histopathology. 2006;48(1):63-74. doi:10.1111/j. 1365-2559.2005.02290.x

5. Thompson LDR, Lau SK. Sinonasal Tract Solitary Fibrous Tumor: A Clinicopathologic Study of Six Cases with a Comprehensive Review of the Literature. Head Neck Pathol. 2018;12(4):471-480. doi:10.1007/s12105-017-0878-y

6. Cantone E, Cavaliere M, Di Lullo AM et al. Immunohistochemical patterns in the differential diagnosis of rhinopharyngeal granulocytic sarcoma. Oncol Lett. 2016;12(4):2777-2781. doi:10.3892/ol. 2016.5009

7. Sireci F, Lorusso F, Martines F, et al. Guide to

management of complications in endoscopic sinus surgery (ESS). Advances in Health and Disease. 2021. Chapter 4, Nova Science Publisher, Inc. New York.

8. Lorusso F, Dispenza F, Sireci F, et al. A Comparative Double Blind Study of Nasal Dressing Sponge® versus Merocel® as Nasal Pack after Nasal Surgery. Iran J Otorhinolaryngol. 2021; 33(119):369-373.doi:10.22038/IJORL.2021.49606. 2649

9. Melroy CT, Senior BA. Benign sinonasal neoplasms: a focus on inverting papilloma. Otolaryngol Clin North Am. 2006;39(3):601-617, x. doi:10. 1016/j. otc.2006.01.005

10. Le QT, Fu KK, Kaplan M et al. Treatment of maxillary sinus carcinoma: a comparison of the 1997 and 1977 American Joint Committee on cancer staging systems. Cancer. 1999;86(9):1700-1711.

11. Tiwari R, Hardillo JA, Mehta D, et al. Squamous cell carcinoma of maxillary sinus. Head Neck. 2000;22(2):164-169. doi:10.1002/(sici)1097-0347 (200003) 22:2<164::aid-hed8>3.0.co;2-#

12. Magnani C, Ciambellotti E, Salvi U et al. (The incidence of tumors of the nasal cavity and the paranasal sinuses in the district of Biella, 1970-1986). Acta Otorhinolaryngol Ital Organo Uff Della Soc Ital Otorinolaringol E Chir Cerv-facc. 1989; 9(5):511-519.

13. Muir CS, Nectoux J. Descriptive epidemiology of malignant neoplasms of nose, nasal cavities, middle ear and accessory sinuses. Clin Otolaryngol Allied Sci. 1980;5(3):195-211. doi:10.1111/j.1365-2273. 1980.tb01647.x

14. Zyłka S, Bień S, Kamiński B et al. (Epidemiology and clinical characteristics of the sinonasal malignancies). Otolaryngol Pol Pol Otolaryngol. 2008;62(4):436-441. doi: 10.1016/S0030 - 6657(08)70287-7

15. Barbieri PG, Lombardi S, Candela A, Festa R. (Nasal sinus cancer registry of the province of Brescia). Epidemiol Prev. 2003;27(4):215-220.

16. Cavaliere M, Piro E, Mascolo M, et al. Clinical management of extrapleural septal solitary fibrous tumor: A case report. Oncol Lett. 2020;20(3):2465-2468. doi:10.3892/ol.2020.11789

17. Ashraf MJ, Azarpira N, Khademi B et al. Extramedullary plasmacytoma of the nasal cavity report of three cases with review of the literature. Iran Red Crescent Med J. 2013;15(4):363-366. doi:10.5812/ircmj.2209

18. Liu TR, Yang AK, Chen FJ, et al. (Extramedullary plasmacytoma in the head and neck: a report of 10 cases and literature review). Ai Zheng Aizheng Chin J Cancer. 2005;24(6):714-717. **19.** Rizzo S, Giunta A a. M, Pennacchi A. Sinonasal and rhinopharyngeal solitary fibrous tumour: a case report and review of the literature. Acta Otorhinolaryngol Ital Organo Uff Della Soc Ital Otorinolaringol E Chir Cerv-facc. 2015;35(6):455-458. doi:10.14639/0392-100X-163813

20. Fujikura T, Ishida M, Sekine K et al. Solitary fibrous tumor arising from the superior nasal turbinate: a case report. J Nippon Med Sch. 2012; 79(5): 373-6. doi: 10.1272/jnms.79.373. PMID: 23123395.

21. Janjua A, Sklar M, Macmillan C et al. Endoscopic resection of solitary fibrous tumors of the nose and paranasal sinuses. Skull Base. 2011 Mar; 21(2):129-34. doi: 10.1055/s-0031-1275259. PMID: 22451814; PMCID: PMC3312588.

22. Eloy PH, Nollevaux MC, Watelet JB et al. Endonasal endoscopic resection of an ethmoidal solitary fibrous tumor. Eur Arch Otorhinolaryngol. 2006 Sep;263(9):833-7. doi: 10.1007/s00405-006-0073-3. Epub 2006 Jun 9. PMID: 16763824.

23. Hicks DL, Moe KS. Nasal solitary fibrous tumor arising from the anterior cranial fossa. Skull Base. 2004 Nov;14(4):203-7. doi: 10.1055/s-2004-860951. PMID: 16145606; PMCID: PMC1151693.
24. Bekers EM, van Engen-van Grunsven ACH, Groenen PJTA, et al. Metastatic melanoma mimicking solitary fibrous tumor: report of two cases. Virchows Arch Int J Pathol. 2014;464(2):247-251. doi:10.1007/s00428-014-1542-5

25. Konstantinidis I, Triaridis S, Triaridis A et al. A rare case of solitary fibrous tumor of the nasal cavity. Auris Nasus Larynx. 2003 Aug;30(3):303-5. doi: 10.1016/s0385-8146(03)00064-6. PMID: 12927298.

26. Sireci F, Dispenza F, Lorusso F et al. Tumours of Nasal Septum: A Retrospective Study of 32 Patients. Int J Environ Res Public Health. 2022; 19(3):1713. doi:10.3390/ijerph19031713

27. Canevari FR, Sireci F, Sollini G. Huge Septal Schwannoma: Endoscopic Transnasal Resection Using Disassembling Technique. The Rhinologist. 2017, 4:4-11.