Iranian Journal of Otorhinolaryngology, Vol.36(2), Serial No.133, Mar-2024



Hematological Indices in COVID-19 Patients with Rhinosinusitis Mucormycosis

Seyedeh Sabereh Mojtahedi¹, *Hossein Zarrinfar², Mehdi Bakhshaee³

Abstract

Introduction:

Rhinosinusitis mucormycosis (RM) is an invasive opportunistic fungal infection, especially among COVID-19 patients. The current study aimed to assess the peripheral blood hematological disorders of COVID-19 patients-associated RM.

Materials and Methods:

During ten month, in two COVID-19 centers in Mashhad, Iran, from June 2021 to March 2022, eightythree patients suspected of COVID-19 with rhinosinusitis or rhino-orbital mucormycosis participated in this study. The hematological indices of these patients were measured by independent sample T-test or Mann-Whitney test for quantitative data, and the qualitative variables were analyzed using Chisquare or Fisher's exact test in SPSS version 20 at a significance level of 0.05.

Results:

Of the COVID-19 patients, 40 (48.2%) were affected by RM, and leukocytosis due to neutrophilia was observed in 30% of them. Leukocyte counts were normal in 10 (25%) patients, but 1 (2.5%) and 3 (7.5%) had leukopenia and lymphopenia, respectively. Leukocytosis plus lymphopenia was observed in 7 (17.5%) patients. Also, the synchronicity of leukopenia and lymphopenia was seen in 5 (12.5%) patients. Leukopenia, lymphopenia, and neutropenia have occurred concurrently in 2 (5%) patients. The complete blood count (CBC) showed that RBCs, hemoglobin (Hb), hematocrit (HCT), MCH, MCHC, platelet (PLT), and lymphocytes decreased while neutrophils increased.

Conclusion:

Among the hematological parameters, leukocytosis due to neutrophilia and reduction in Hb, HCT, and PLT are more dominant factors in COVID-19 patients-associated RM.

Keywords: COVID-19; Hematological indices; Infection; Mucormycosis.

Received date: 11 Oct 2023 Accepted date: 18 Jan 2024

^{*}Please cite this article; Mojtahedi SS, Zarrinfar H, Bakhshaee M. Hematological Indices in COVID-19 Patients with Rhinosinusitis Mucormycosis. Iran J Otorhinolaryngol. 2024:36(2):399-405. Doi: 10.22038/IJORL.2024.75276.3525

¹Department of Parasitology and Mycology, School of Medicine, Mashhad University of Medical Sciences, Mashhad, Iran.

²Allergy Research Center, Mashhad University of Medical Sciences, Mashhad, Iran.

³Sinus and Surgical Endoscopic Research Center, Mashhad University of Medical Sciences Mashhad Iran. *Corresponding author:

Allergy Research Center, Laboratory of Parasitology and Mycology, Ghaem Hospital, Mashhad University of Medical Sciences, Mashhad, Iran. Email: Zarrinfarh@mums.ac.ir; h.zarrin@gmail.com

Introduction

Globally, the pandemic of the coronavirus disease 2019 (COVID-19) remains a serious health concern. The way that COVID-19 has manifested itself has been variable, ranging from moderate (flu-like symptoms) to severe pneumonia that involves multiple organs and is potentially fatal (1). Numerous opportunistic bacterial and fungal infections have been linked to it (2-4). Mucormycosis is a rare and invasive fungal infection associated with COVID-19 (2). Mucormycosis is a potentially fatal infection that affects patients with a range of risk factors and manifests clinically in multiple (5).

The COVID-19 pandemic has recently resulted in a rise in the prevalence of mucormycosis (6). Due to Mucorales' rapid progression and angioinvasion, they can move from nasal and sinus mucosa into the orbit and brain. According to the rapid progression of rhino-orbital involvement, it is necessary to recognize and treat it to prevent mortality and morbidity (7).

The class Zygomycetes belongs to the order Mucorales, which are found all over nature, particularly in the soil and decomposing plants.

The primary factor that appears to promote Mucorales spore germination in COVID-19 patients is an optimal milieu consisting of low oxygen (hypoxia), high glucose (diabetes, steroid-induced hyperglycemia), acidic medium (metabolic acidosis), elevated iron (high ferritin levels), variations in immune blood cell function and count, and reduced phagocytic activity of white blood cells (WBC) (8,9). However, like other invasive filamentous fungal infections, mucormycosis lacks specific clinical or radiological findings (3,10). Consequently, the differential diagnosis of mucormycosis continues to present difficulties, and successful treatment depends on an early and precise diagnosis (9). Certain results from laboratory tests may be useful to show the patient's condition and prognosis (11). One of these screening assays is assessing and following-up on hematological disorders via a blood cell count (CBC) test, contributing to better clinical management decisions (8). Most common laboratory findings have shown lymphopenia (11,12). However, comprehensive information about the changes in blood factors in COVID-19 patients- associated rhinosinusitis mucormycosis (RM) has yet to be available. Therefore, this study was aimed to evaluate the hematologic indices in patients with COVID-19 -associated with RM in northeastern Iran, a country in the Middle East.

Materials and Methods

This study was approved by the Ethics Committee (ethics code: IR.MUMS. MEDICAL. REC.1400.759).

The inclusion criteria were patients with COVID-19 with a probable diagnosis of invasive fungal rhinosinusitis, and our exclusion criteria were patients whose rhinosinusitis was not confirmed by laboratory methods. The eighty-three COVID-19 patients with suspected fungal rhinosinusitis were included in this study.

The patients were admitted to two main COVID-19 Hospital centers (Ghaem and Imam Reza) in Mashhad, Iran (June to March 2022). All patients confirmed COVID-19 positivity by real-time Polymerase Chain Reaction (PCR) and chest computed tomography (CT) scan. Among the suspected patients, forty were confirmed as RM using mycological procedures. RM was confirmed by examining 20% potassium hydroxide (KOH), cultivation on Sabouraud dextrose agar, and morphological identification. Finally, Mucorales species were identified using the molecular method (PCR- Sequencing). Also, histopathological investigation confirmed the mucormycosis. The characteristics of COVID-19-associated patients with RM were recorded, including demographic information and laboratory findings. The hematological indices such as red blood cells (RBC), white blood cells (WBC), and platelets (PLT), as well as hemoglobin (Hb), hematocrit (HCT), mean hemoglobin amount per red blood cell (MCH), and the mean amount of hemoglobin relative to the size of the cell (hemoglobin concentration) per red blood cell (MCHC) were accurately measured and evaluated for any abnormalities. The abnormalities were considered based on the first laboratory examination, compared to the laboratory examination on the day of confirmation of fungal rhinosinusitis. In this study, all analyses were performed using SPSS for Windows, Version 22 (SPSS Inc., Chicago) and Analyse-it for Microsoft Excel (Analyse-it Software, Ltd.). All quantitative variables were expressed as mean \pm SD for variables with normal distributions and as median (Percentile 25-75) for variables with a non-normal distribution. The Tannery, and 91 Kirkstall

Hematological Indices, Mucormycosis

Leeds. United Kingdom). Road. The Kolmogorov-Smirnov and Shapiro-Wilk tests evaluated the normal distribution of the data before further analysis. Identifier statistics are provided as mean ± SD and median (interquartile range, IQR). Intergroup comparisons of clinical and hematological parameters were evaluated by an independent sample t-test or Mann-Whitney test for quantitative data. Frequency (percentage) was used to describe qualitative variables and compared using Chisquare or Fisher's exact test. The confidence interval was 95%, and the significance level was P < 0.05.

Results

Among the 83 COVID-19 patients, 40 patients also showed RM. The patients had an age range

of 43–80 years, with a mean age of 62.85 years and an SD of 7.6). Among the 15 patients with diabetes mellitus, 7 (47%) were male and 8 (53%) were female. Additionally, 3 of the 15 patients with diabetes mellitus (20%) died.

The most common laboratory abnormalities among the patients included leukocytosis (due to neutrophilia) in 12 (30%) cases. Leukocyte counts were normal in 10 (25%) cases, but 1 (2.5%) had leukopenia, and 3 (7.5%) had lymphopenia. Leukocytosis plus lymphopenia was observed in 7 (17.5%).

The synchronicity of leukopenia and lymphopenia was seen in 5 (12.5%) of patients, and leukopenia, lymphopenia, and neutropenia occurred in 2 (5%) patients concurrently (Figure 1).

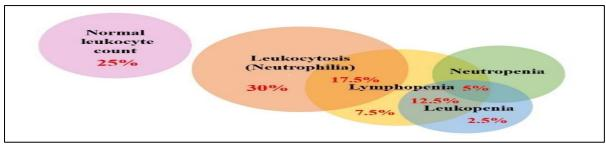

Fig 1: The frequency of white blood cell (WBC) disorders among patients with COVID-19-associated rhinosinusitis mucormycosis

The CBC results, such as RBCs, PLT, lymphocytes (absolute and percentage), Hb, HCT, MCH, and MCHC were decreased while the neutrophils (absolute and percentage) were increased. They did not show significant differences among the male and female groups (P value: 0.582). The comparison of blood test results in the two groups showed that the average WBC count in males was 9.5 (7.7–14.1)×10³/µL, the RBC count was 3.7 (3.3–4.3) ×10⁶/µL, the PLT count was 144 (120–274) ×10³/µL and Hb was 11.5 (9.3–12.4) g/dL. In the female group, the average WBC count was

8.5 (7.5-14.6) $\times 10^{3}/\mu$ L, the RBC count was 3.4 $(3.2-3.8) \times 10^{6}$ /µL, the PLT count was 145 (94– 219) $\times 10^{3}/\mu$ L and Hb was 10 (9–10.7) g/dL. The differences in the hematological parameters between these two groups are shown in Table 1. The Hb level, HCT%, and PLT count in 80% of dead patients were lower than reference ranges. Also, 86, 87, and 41 percent of patients in the survivor group had low Hb, HCT, and PLT levels, respectively. The differences between the survivor and dead groups were not statistically significant (P value: 0.147) (Figure 2).

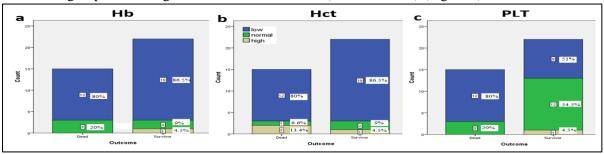

Fig 2: The comparison of hemoglobin (Hb), hematocrit (HCT), and platelet (PLT) indices between dead and survivor groups

Table 1: Hematological parameters in patients with COVID-19-associated rhinosinusitis mucormycosis.

Parameters		Total (n = 40)	Male (n = 17)	Female (n = 23)	P value *
Age (years)	$Mean \pm SD$	62.85 ± 7.6	65.7 ± 8.7	60.7 ± 5.9	0.035**
WBC (×10 ³ /µL)	Median (IQR [#])	8.6 (7.4–14.9)	9.5 (7.7–14.1)	8.5 (7.5–14.6)	0.891
RBC (×10 ⁶ /µL)	Median (IQR)	3.4 (3.2–4.1)	3.7 (3.3–4.3)	3.4 (3.2–3.8)	0.292
Hb (g/dL)	Median (IQR)	10 (9.1–11.8)	11.5 (9.3–12.4)	10 (9–10.7)	0.151
HCT (%)	Median (IQR)	31.2 (28.3–35.5)	31.8 (28.1–36.6)	30.8 (27.9–32.9)	0.122
MCV (fL)	$Mean \pm SD$	87.7 ± 4.5	89 ± 5.2	86.7 ± 3.8	0.116
MCH (pg)	$Mean \pm SD$	28.5 ± 2.2	29.12 ± 2.6	28.1 ± 1.7	0.193
MCHC (g/dl)	Median (IQR)	32.5 (31.6–33)	32.9 (32–34.5)	32.5 (31-32.9)	0.407
RDW-CV (%)	Median (IQR)	14.7 (13.5–16.3)	14.9 (13.5–15.9)	15.2 (13.7–16.3)	0732
NEUT (%)	Median (IQR)	73.3 (66.6–87)	80.6 (72-87.5)	72.7 (69.6–85.4)	0.345
LYMPH (%)	$Mean \pm SD$	16.1 ± 9.9	15.4 ± 10.4	16.7 ± 9.8	0.693
Mix (%)	Median (IQR)	6.1 (4.3–8.5)	6.2 (4–6.5)	5.1 (4.7–9)	0.866
PLT (×10 ³ /µL)	Median (IQR)	146.5 (94.5–273)	144 (120–274)	145 (94–219)	0.989
MPV(fL)	Median (IQR)	9.4 (8.3–10.6)	9.1 (8.2–10.6)	9.3 (8.9–10.6)	0.450

Abbreviations: F: Female, M: Male, RBC: Red Blood Cell Count, Hb: Hemoglobin, HCT (%): Hematocrit, MCV: Mean Cell Volume, MCH: Mean Cell Hemoglobin, MCHC: Mean Cell Hemoglobin Concentration, RDW-CV: Red Blood Cell Distribution Width-CV, WBC (%): % of White Blood Cells, NEUT (%): % of Neutrophils, LYMPH (%): % of Lymphocytes, MONO (%): % of Monocytes, EO (%): % of Eosinophils, BASO(%): % of basophils, PLT: Platelet Count, MPV: Mean Platelet Volume, PDW: Platelet distribution width, Mix: contains Monocytes, Basophile and Eosinophil percent. Continuous data were expressed as Mean± SD or Median (Percentile 25-75) for quantitative variables, based on normal or non-normal distribution. *compared to male and female groups, **the differences were significant, #: Interquartile range.

The lowest Hb level, HCT, and PLT count were 6.8 g/dL, 21.1 %, $28 \times 10^3/\mu$ L, respectively, and belonged to a 56 years old female patient with 6% monocytes, 22% band cells, and also two nucleated RBC (NRBC) that died. Additionally, macrocytic, hypochromic, and rouleaux formations were seen in the peripheral blood smear of a 64-year-old male patient who had diabetes and was discharged with partial recovery.

Discussion

Invasive fungal diseases are an increasing public health threat and also raise the risk of mortality in patients at elevated risk. Advances in biomedical and surgical treatments for conditions including cancer, critical illness, transplantation, and HIV have resulted in an expanding population of immunocompromised patients susceptible to fungal infections (2,8, 13). Fungal infections can also complicate other illnesses, as has been clearly illustrated by the impact of mucormycosis on the COVID-19 pandemic. Several studies were reported secondary infections among COVID-19 patients (2-4). According to Jeong et al., diabetes mellitus is a significant risk factor for mucormycosis, as evidenced by a meta-analysis involving 851 patients with mucormycosis (9).

Similarly, diabetes was observed in 37.5% of patients in this current study. Also, Arjun *et al.* describe ten patients affected by rhino-orbital mucormycosis (ROM) from India, and all of them had uncontrolled diabetes (14). In contrast, Veisi et al. reported 2 cases of ROM and found that none had diabetes (15).

In our study, we observed a higher mortality rate among diabetic patients. Kamat *et al.* analyzed 261 cases of COVID-19associated mucormycosis (CAM) affecting the head-and-neck region, with a mortality rate of 25.6% in their systematic review (7). However, despite the growing recognition of the threat of fungal infections, advancements in diagnostics and treatments have not kept pace (7,9).

The hematology laboratory results are significant because they offer helpful prognostic indicators (11,16). Hence, early diagnosis and

aggressive surgical debridement to control the underlying condition can improve the prognosis (1). Patients with phagocyte deficiency or compromised phagocytic function have been shown in multiple studies to be more susceptible to mucormycosis (17).

To be consumed by phagocytic cells, Mucorales hyphae are too big. Most of this role is played by neutrophils, even though macrophages and monocytes can also harm hyphae. In addition, interactions between several potential oxidative and non-oxidative antihyphal mechanisms could characterize the host's capacity to control fungal infections (11,16,17).

Uncontrolled hyperglycemia could impair phagocytic dysfunction in immune blood cells. Therefore, COVID-19 patients are more likely to be affected by invasive fungal infections (17). Hematological indices such as leukocytes and neutrophil count can be useful indicators for predicting the infection's severity and predicting the need for additional care (18).

The incidence of mucormycosis in COVID-19 patients appears to be higher in cases of neutrophilic leukocytosis, severe lymphopenia (more T cells than B cells), inhibitory cytokines, and chemokines when combined with a high and prolonged dose of steroid treatment (6). Jain et al. Pointed out that 65 percent of the 95 post-COVID-19 patients with invasive mucormycosis of the head and neck region had neutrophilic infiltrate with \leq 50% tissue necrosis (19). Similarly, according to the current study, neutrophilic leukocytosis was more common in COVID-19-associated RM than neutropenia. Observing hematological changes in COVID-19- patients associated with mucormycosis can predict that patients will need further care and assess the risk of serious disease progression. Based on the CBC results, clinicians can make a probable decision according to the patient's clinical signs and underlying diseases (20). Zhang et al. also found that the percentage of neutrophils and lymphocytes has a remarkable diagnostic index. They demonstrated that WBCs, including the percentage and absolute count of neutrophils, were significantly higher in the severe COVID-19 patients, while the percentage and count of lymphocytes and monocyte percentage were significantly lower (21). In line with our current investigation, our data revealed that neutrophilia and lymphopenia were prevalent

among the patients. Specifically, we observed an elevation in the absolute neutrophil count. Additionally, the male group exhibited a higher percentage of neutrophils than the female group, although these variances did not reach statistical significance. Conversely, we found a decrease in lymphocyte count. This pattern is in line with the findings of Wang et al., who studied 138 COVID-19 patients. Their results indicated a significantly higher number of peripheral blood neutrophils in the group that died than those that survived (22). Moreover, Hb and HCT are the most notable and significant indices that have been published in COVID-19 research (23,24). According to a meta-analysis research involving 224 COVID-19 patients in the most critical condition. Hb levels were considerably lower in severe cases (25). Hb reduction could be a sign of a developing disease. However, age, gender, and underlying disease are also distracting factors in these patients (25). In the study of Henry et al., a reduction in Hb levels was observed among 2984 patients (26). In our study, the average Hb level in females was lower than in males. Also, our data revealed that Hb levels are reduced in 65% of males and 91% of females. A metaanalysis study on iron metabolism in COVID-19 patients demonstrated that the median (IOR) RBC count was 9.9 $(4.6-14.1) \times 10^{6} / \mu L$, and Hb was 12.4 (6.5–26.4) g/dL (25). Elevated RBC distribution width (RDW), another parameter of the CBC test, can determine variations of RBC in volume and size. Also, it is an important marker of disease progression and worsening (27). In the study by Aydemir *et al.*, a decrease in PLT counts and an increase in MPV values were seen in fungal septic patients (28). In our study, the mean PLT count was lower than the reference range, and the mean platelet volume (MPV) was normal. The present study has some limitations, including a relatively small population. Additionally, we could evaluate a limited number of hospital centers.

Conclusion

Hematological parameters, particularly leukocytosis driven by neutrophilia, emerged as prominent indicators in patients with COVID-19-associated RM. Additionally, reductions in Hb, HCT, and PLT suggest the potential utility of these parameters as biomarkers in this patient population.

Acknowledgments

We would also like to thank the Clinical Research Development Center, Ghaem Hospital, Mashhad University of Medical Sciences for their assistance in this manuscript.

References

1. Frater JL, Zini G, d'Onofrio G, Rogers HJ. COVID-19 and the clinical hematology laboratory. International journal of laboratory hematology. 2020; 42:11-8.

2. Zhou P, Liu Z, Chen Y, Xiao Y, Huang X, Fan X-G. Bacterial and fungal infections in COVID-19 patients: a matter of concern. Infection Control & Hospital Epidemiology. 2020;41(9):1124-5.

3. Hosseinikargar N, Basiri R, Asadzadeh M, Najafzadeh MJ, Zarrinfar H. First report of invasive Aspergillus rhinosinusitis in a critically ill COVID-19 patient affected by acute myeloid leukemia, northeastern Iran. Clinical case reports. 2021;9(10).

4. Arastehfar A, Shaban T, Zarrinfar H, Roudbary M, Ghazanfari M, Hedayati M-T, et al. Candidemia among Iranian patients with severe COVID-19 admitted to ICUs. Journal of Fungi. 2021;7(4):280.

5. Dolatabadi S, Ahmadi B, Rezaei-Matehkolaei A, Zarrinfar H, Skiada A, Mirhendi H, et al. Mucormycosis in Iran: A six-year retrospective experience. Journal de mycologie medicale. 2018; 28(2): 269-73.

6. Mishra N, Mutya VSS, Thomas A, Rai G, Reddy B, Mohanan AA, et al. A case series of invasive mucormycosis in patients with COVID-19 infection. Int J Otorhinolaryngol Head Neck Surg. 2021; 7(5): 867-70.

7. Kamat M, Datar U, Byakodi S, Kamat S, Kumar VV. COVID-19-associated mucormycosis of headand-neck region: A systematic review. Journal of Clinical and Translational Research. 2022;8(1):31.

8. Dogra S, Arora A, Aggarwal A, Passi G, Sharma A, Singh G, et al. Mucormycosis amid COVID-19 crisis: pathogenesis, diagnosis, and novel treatment strategies to combat the spread. Frontiers in microbiology. 2022;12:4005.

9. Jeong W, Keighley C, Wolfe R, Lee WL, Slavin M, Kong D, et al. The epidemiology and clinical manifestations of mucormycosis: a systematic review and meta-analysis of case reports. Clinical microbiology and infection. 2019;25(1):26-34.

10. Kashefi E, Seyedi SJ, Zomorodian K, Zare Shahrabadi Z, Zarrinfar H. Successful treatment of pulmonary aspergillosis due to Aspergillus fumigatus in a child affected by systemic lupus erythematosus: A case report from Northeastern Iran. 2021;9(5):e04248.

11. Smith AC, Morran LT, Hickman MA. Host defense mechanisms induce genome instability leading to rapid evolution in an opportunistic fungal

pathogen. Infection and Immunity. 2022; 90(2): e00328-21.

12. Peeri NC, Shrestha N, Rahman MS, Zaki R, Tan Z, Bibi S, et al. The SARS, MERS and novel coronavirus (COVID-19) epidemics, the newest and biggest global health threats: what lessons have we learned? International journal of epidemiology. 2020; 49(3):717-26.

13. Zarrinfar H, Makimura K, Satoh K, Khodadai H, Mirhendi H. Incidence of pulmonary aspergillosis and correlation of conventional diagnostic methods with nested PCR and real-time PCR assay using BAL fluid in intensive care unit patients. Journal of clinical laboratory analysis. 2013;27(3):181-5.

14. Arjun R, Felix V, Niyas VKM, Kumar MAS, Krishnan RB, Mohan V, et al. COVID-19-associated rhino-orbital mucormycosis: a single-centre experience of 10 cases. QJM: An International Journal of Medicine. 2021; 114(11): 831-4.

15. Veisi A, Bagheri A, Eshaghi M, Rikhtehgar MH, Rezaei Kanavi M, Farjad R. Rhino-orbital mucormycosis during steroid therapy in COVID-19 patients: A case report. European journal of ophthalmology. 2022;32(4):NP11-NP6.

16. Ibrahim AS, Spellberg B, Walsh TJ, Kontoyiannis DP. Pathogenesis of mucormycosis. Clinical infectious diseases. 2012;54(suppl_1):S16-S22.

17. Horiuchi Y, Hayashi F, Iwasaki Y, Matsuzaki A, Nishibe K, Kaniyu K, et al. Peripheral granular lymphocytopenia and dysmorphic leukocytosis as simple prognostic markers in COVID-19. International journal of laboratory hematology. 2021; 43(6):1309-18.

18. Taj S, Fatima SA, Imran S, Lone A, Ahmed Q. Role of hematological parameters in the stratification of COVID-19 disease severity. Annals of medicine and surgery. 2021;62:68-72.

19. Jain K, Surana A, Choudhary TS, Vaidya S, Nandedkar S, Purohit M. Clinical and histology features as predictor of severity of mucormycosis in post-COVID-19 patients: An experience from a rural tertiary setting in Central India. SAGE Open Medicine. 2022;10:20503121221074785.

20. Organization WH. Laboratory testing for 2019 novel coronavirus (2019-nCoV) in suspected human cases: interim guidance. Laboratory testing for 2019 novel coronavirus (2019-nCoV) in suspected human cases: Interim guidance2020. p. 7-.

21. Zhang H, Cao X, Kong M, Mao X, Huang L, He P, et al. Clinical and hematological characteristics of 88 patients with COVID-19. International journal of laboratory hematology. 2020;42(6):780-7.

22. Wang D, Hu B, Hu C, Zhu F, Liu X, Zhang J, et al. Clinical characteristics of 138 hospitalized patients with 2019 novel coronavirus–infected

pneumonia in Wuhan, China. jama. 2020; 323(11): 1061-9.

23. Lippi G, Mattiuzzi C. Hemoglobin value may be decreased in patients with severe coronavirus disease 2019. Hematology, transfusion and cell therapy. 2020;42:116-7.

24. Liu J, Li S, Liu J, Liang B, Wang X, Wang H, et al. Longitudinal characteristics of lymphocyte responses and cytokine profiles in the peripheral blood of SARS-CoV-2 infected patients. EBioMedicine. 2020;55.

25. Taneri PE, Gómez-Ochoa SA, Llanaj E, Raguindin PF, Rojas LZ, Roa-Díaz ZM, et al. Anemia and iron metabolism in COVID-19: a systematic review and meta-analysis. European journal of epidemiology. 2020;35:763-73.

26. Henry BM, De Oliveira MHS, Benoit S, Plebani M, Lippi G. Hematologic, biochemical and immune biomarker abnormalities associated with severe illness and mortality in coronavirus disease 2019 (COVID-19): a meta-analysis. Clinical Chemistry and Laboratory Medicine (CCLM). 2020; 58(7): 1021-8.

27. Foy BH, Carlson JC, Reinertsen E, Valls RPI, Lopez RP, Palanques-Tost E, et al. Association of red blood cell distribution width with mortality risk in hospitalized adults with SARS-CoV-2 infection. JAMA network open. 2020;3(9):e2022058-e.

28. Aydemir H, Piskin N, Akduman D, Kokturk F, Aktas E. Platelet and mean platelet volume kinetics in adult patients with sepsis. Platelets. 2015; 26(4):331-5.